Metaphysis bone lesion knee

Select this paragraph to edit

- **Cortical lesion of the distal femur, metaphyseal, osteolytic with marginal sclerosis. Upper cortical breach with soft tissue extension.**
- **MRI:** Isointense on T1, hypointense on T2, marked enhancement.
- **Measurement:** 1.8 x 1 x 1 cm
- **Patient:** Male, 44 years old
- **Tender to touch**



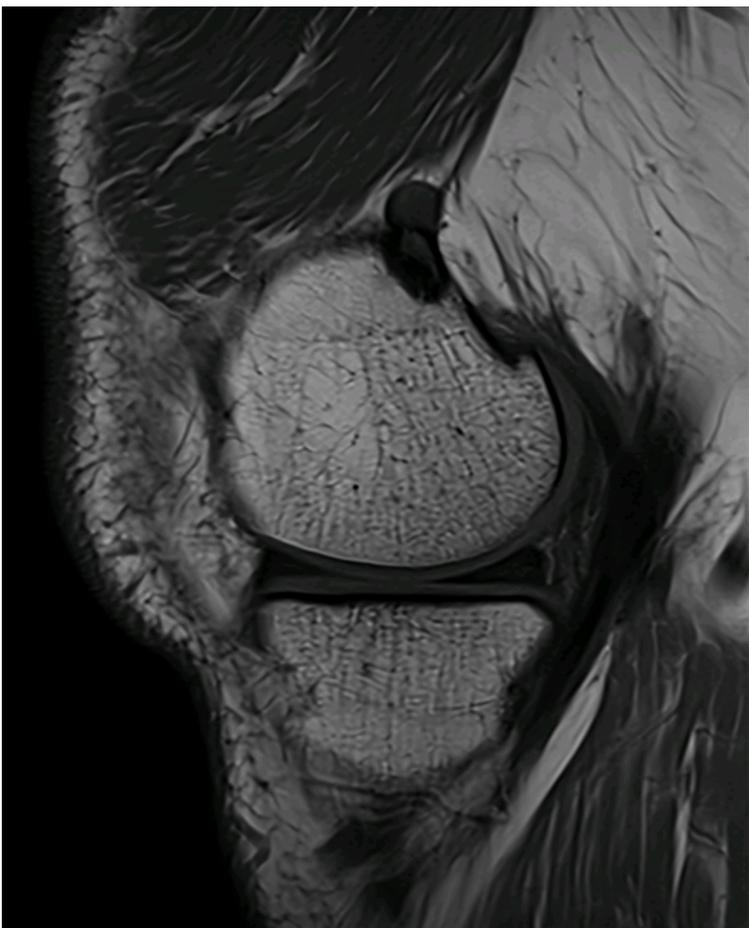

Sag T1



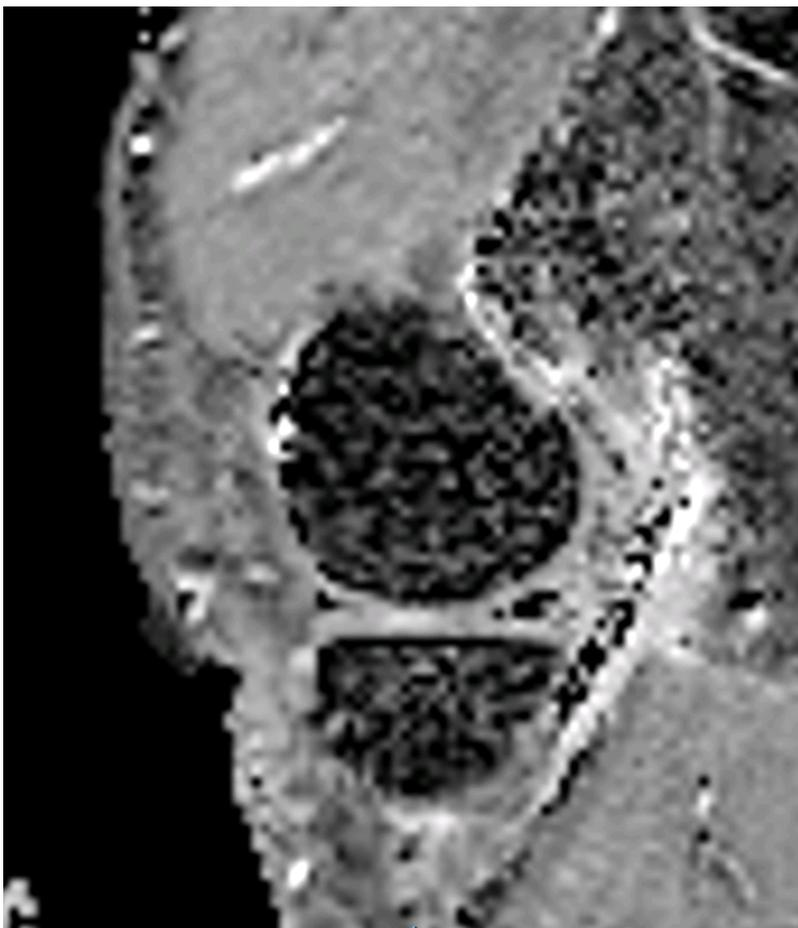

ADC



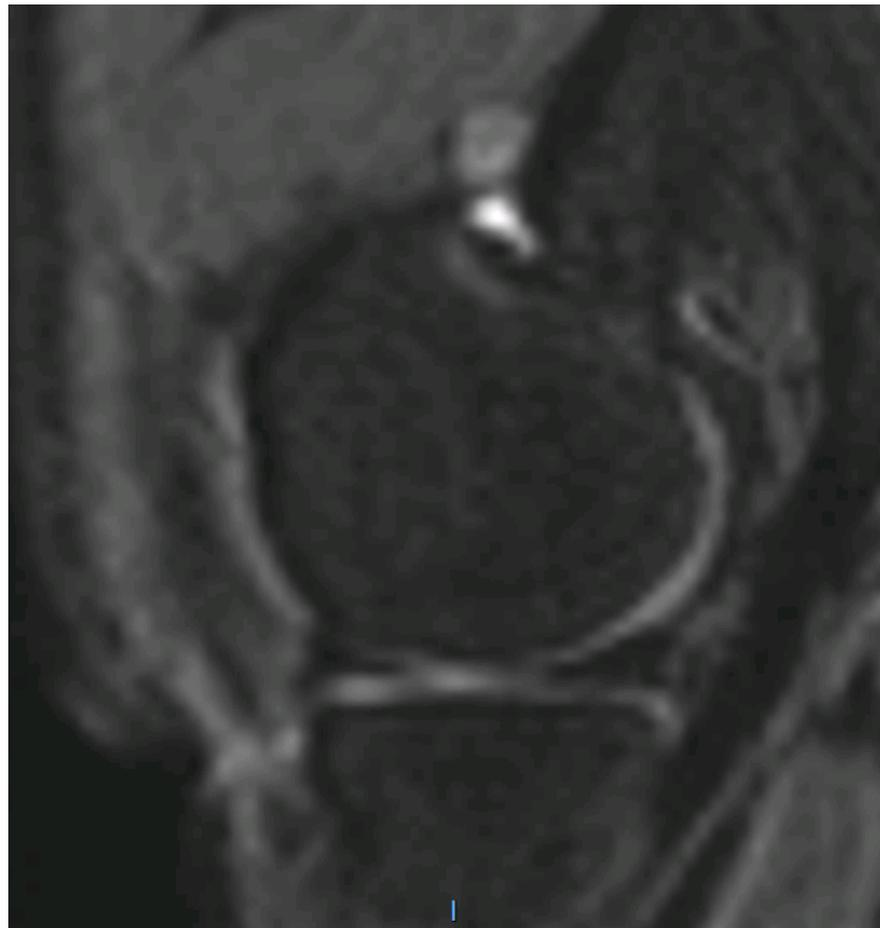

Diffusion



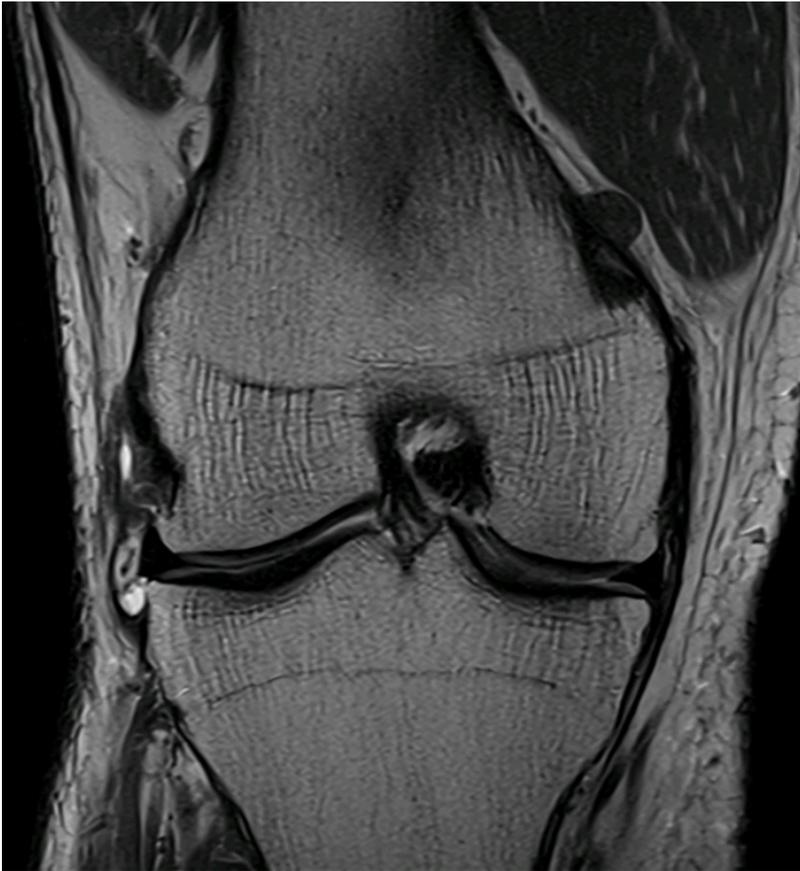

Dixon T2 In



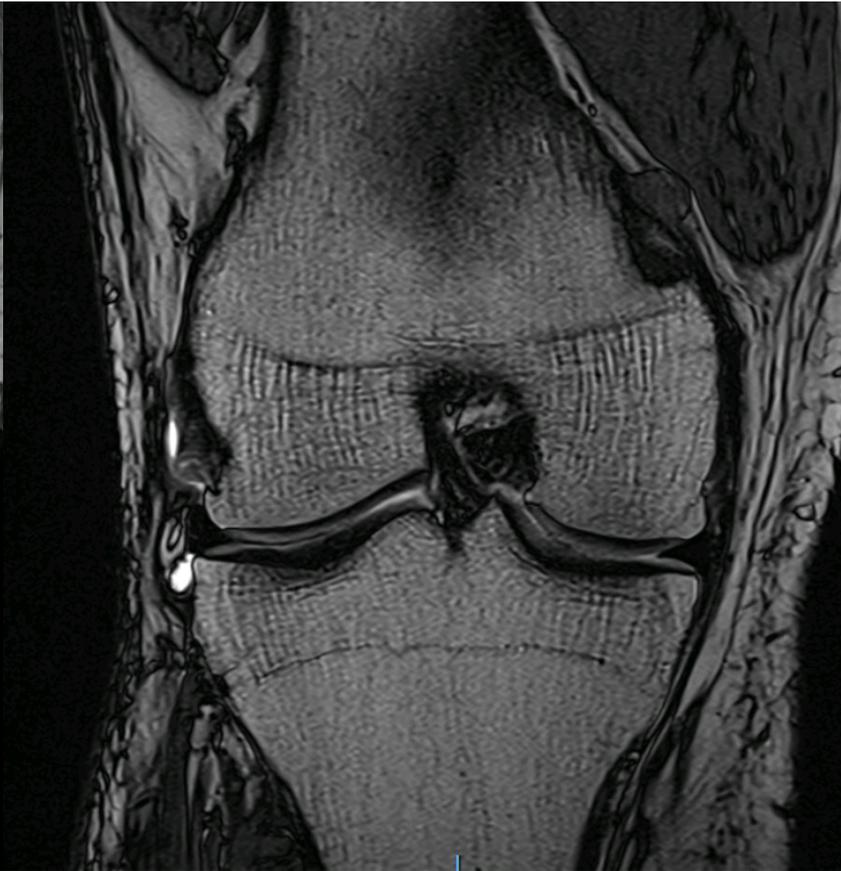

Dixon T2 out



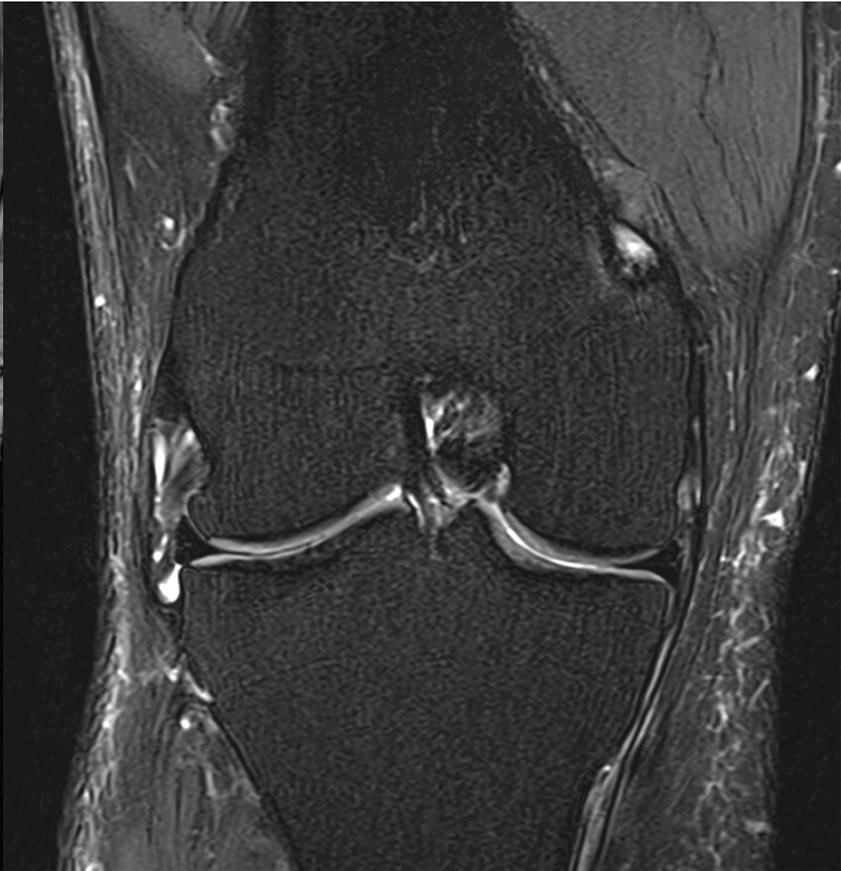

Dixon T2 Water



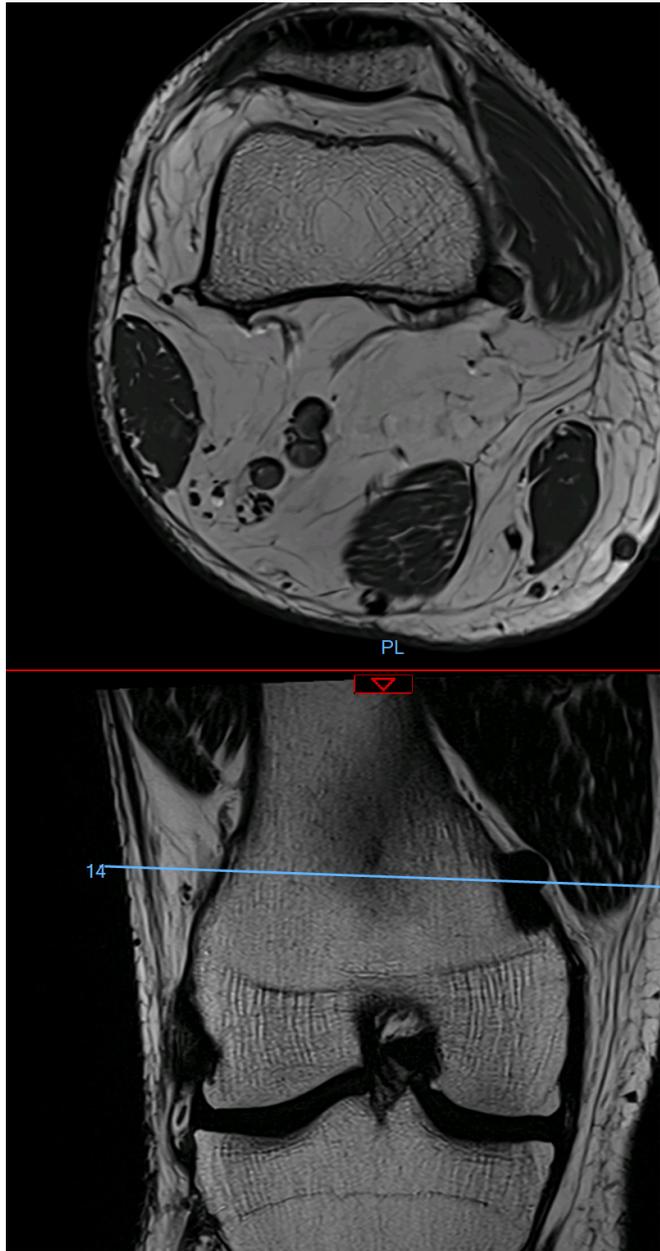

Ax T1 et coro T2 Fat



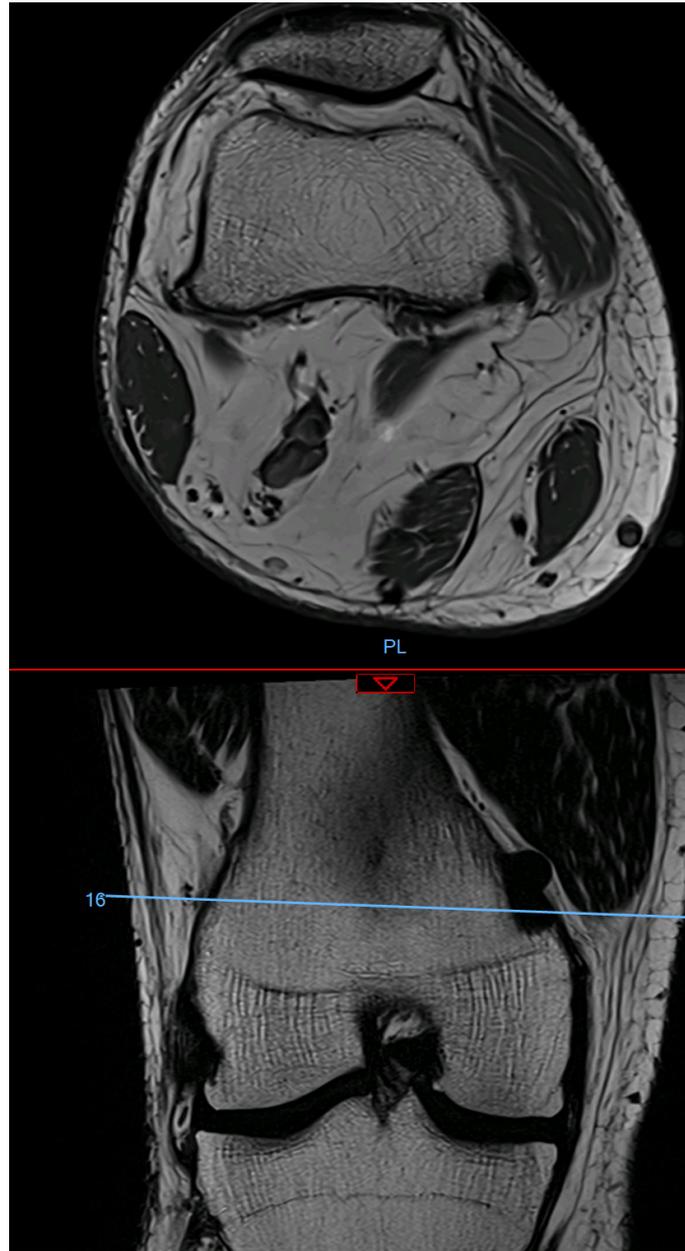

Ax T1 et coro T2 Fat



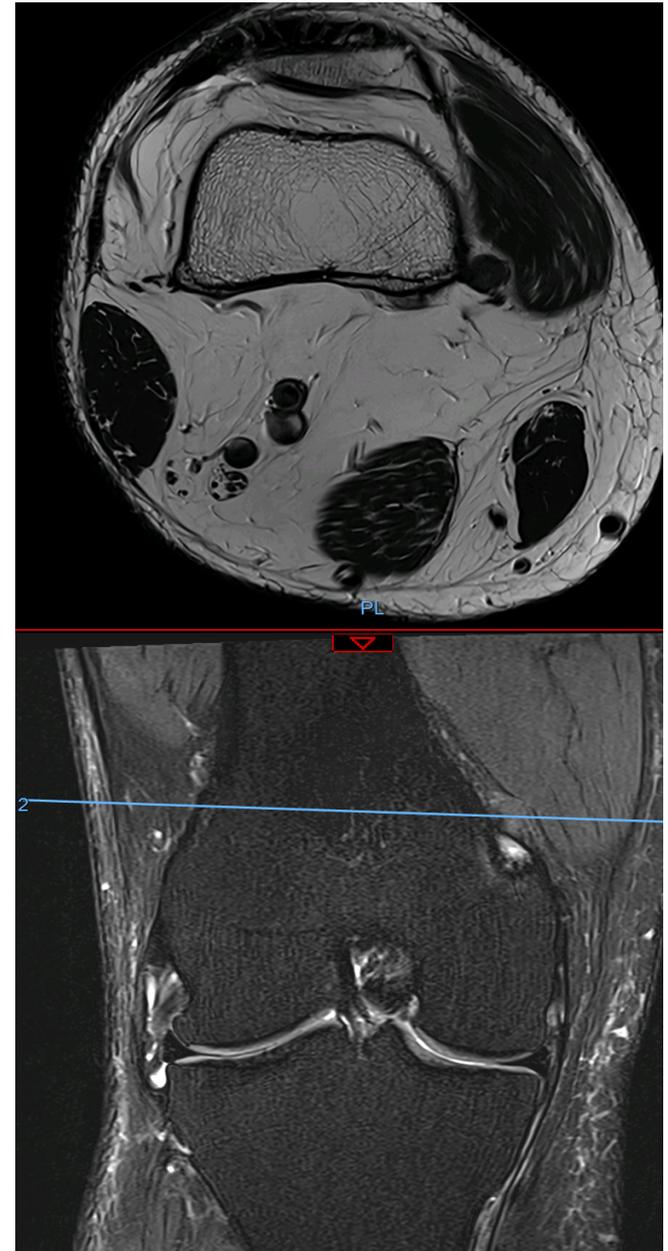

Ax T2 et coro T2 Dixon Water



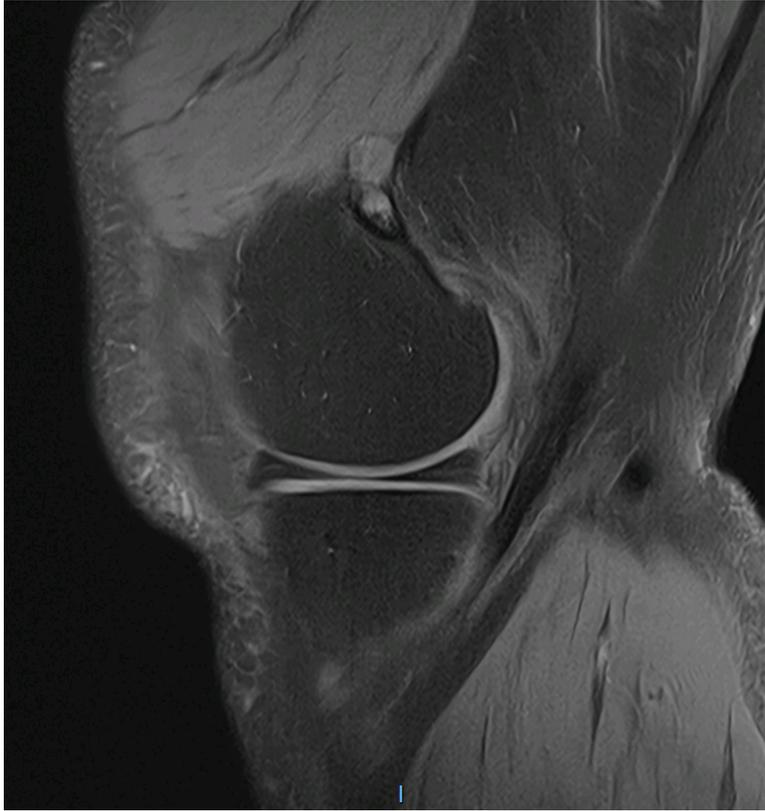

Sag T1 Gd-



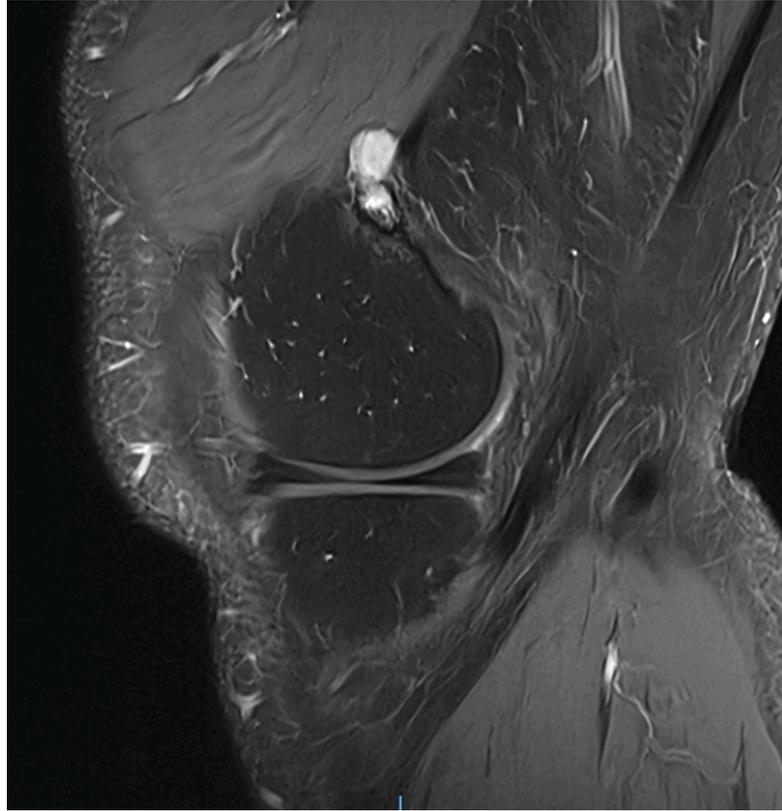

Sag T1 Gd+



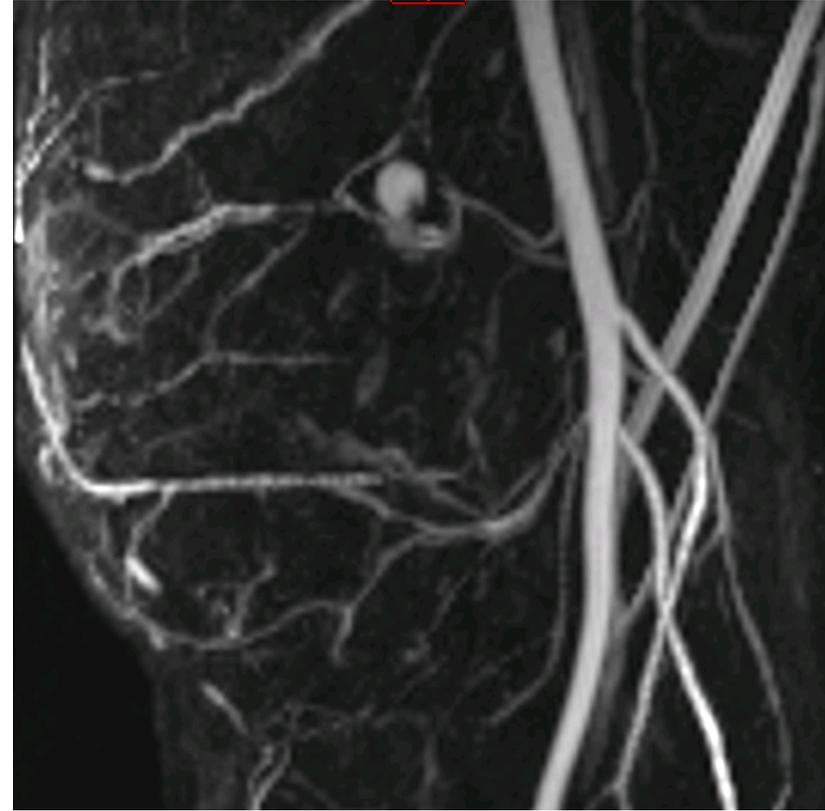

Dynamic

