ILIOPSOAS INJURIES

Dr. Atul K. Taneja, MD, PhD

tanejamsk@gmail.com

Caso 1 – Jiu-jitsu



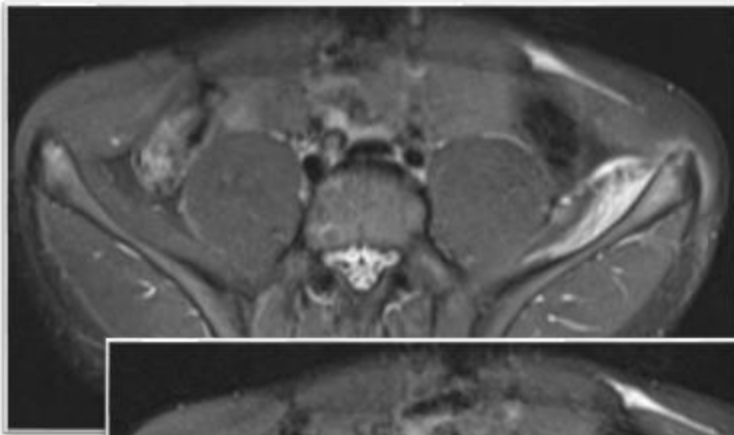

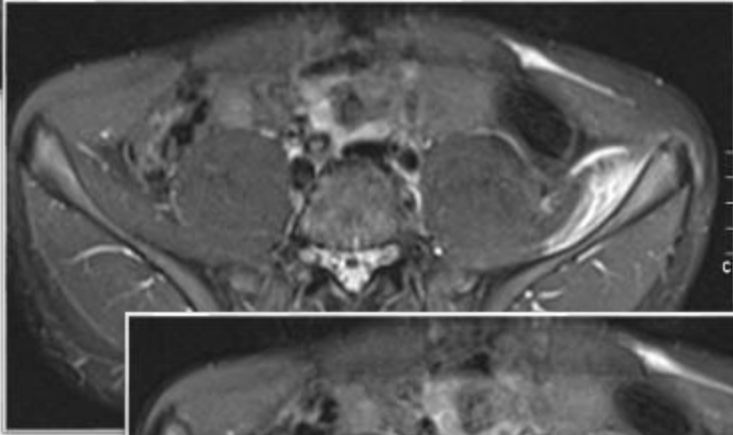

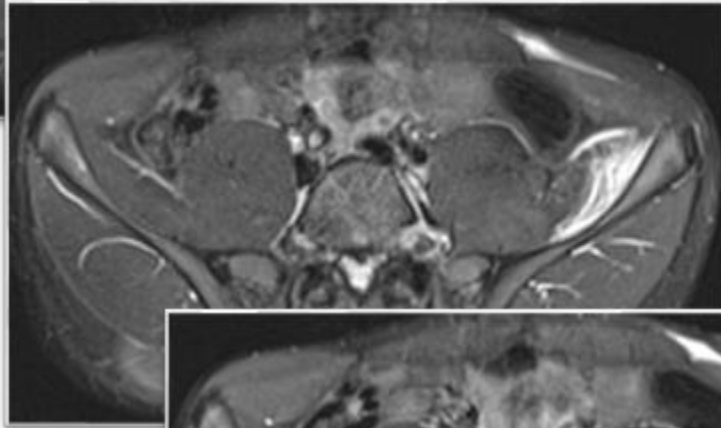

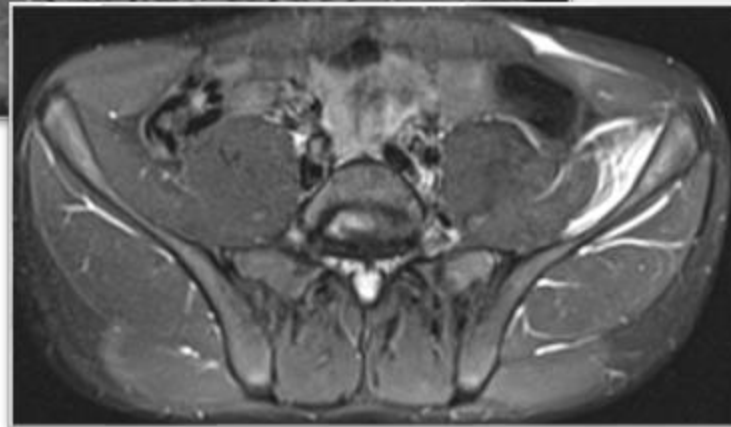

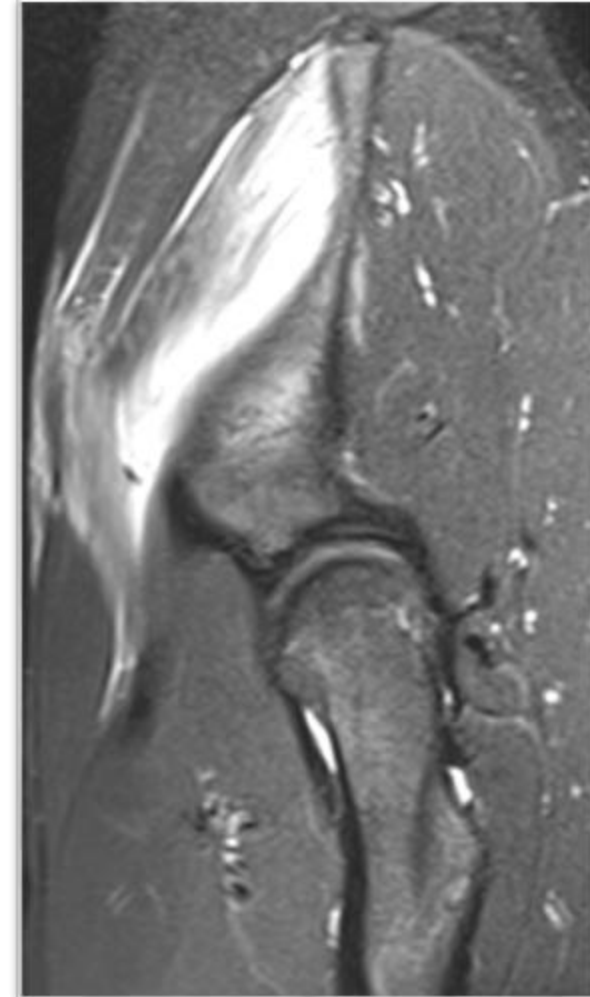

Caso 2 – Ginasta



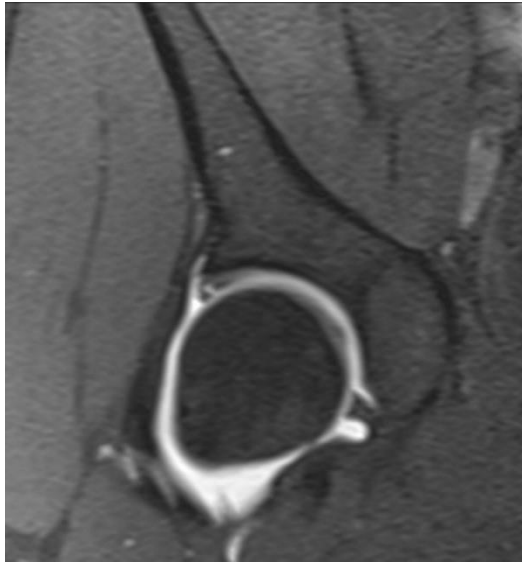

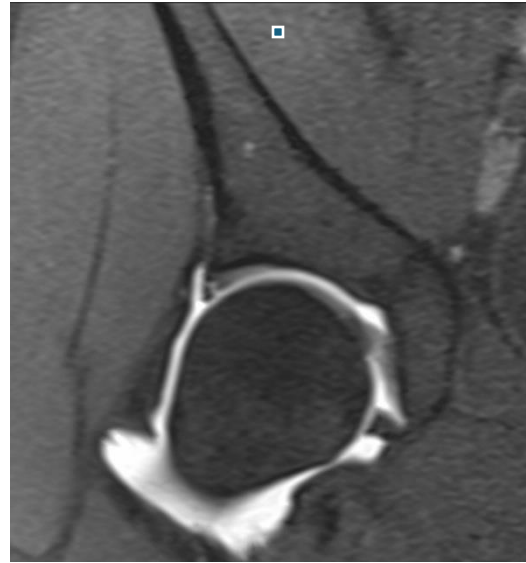

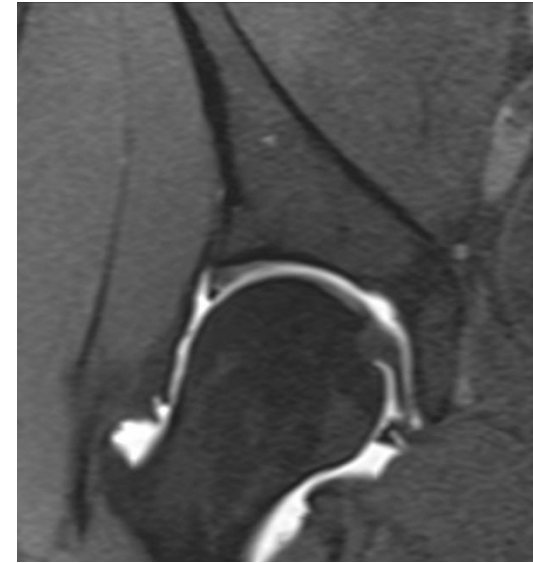

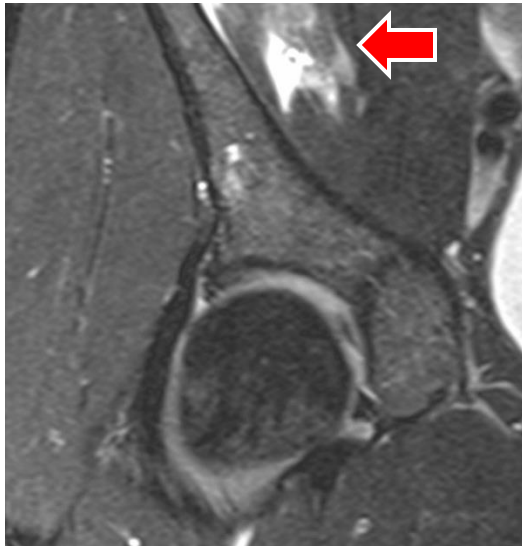

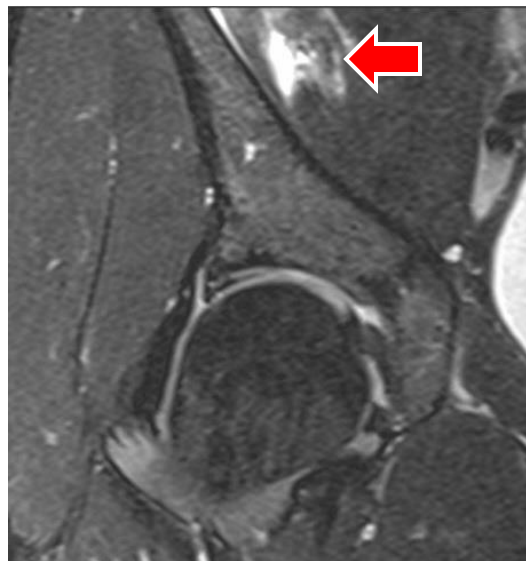

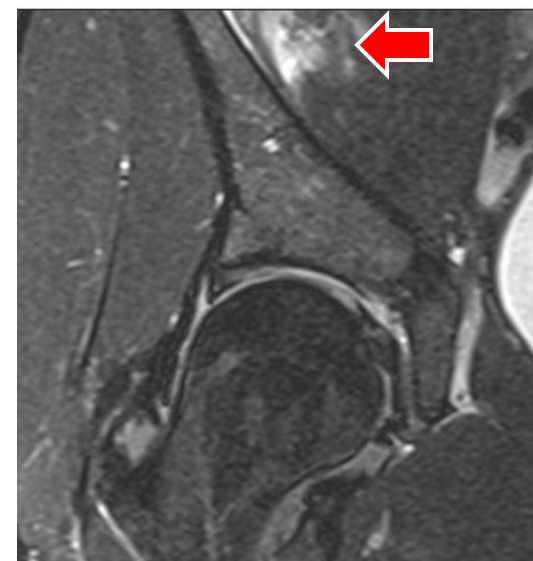

ARTRO-RM



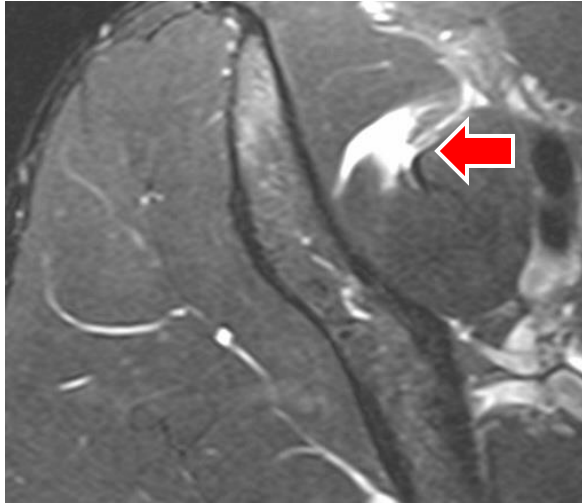

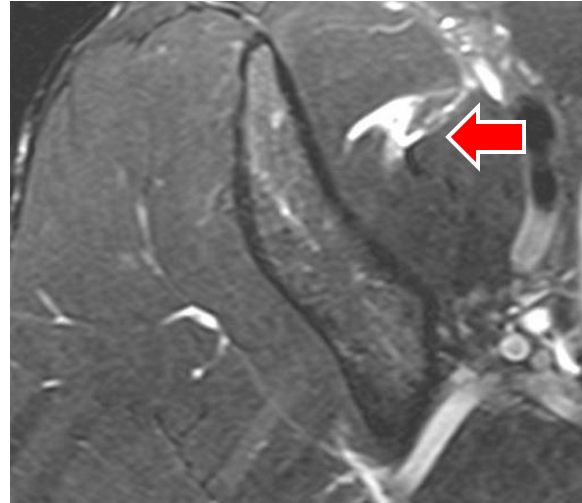

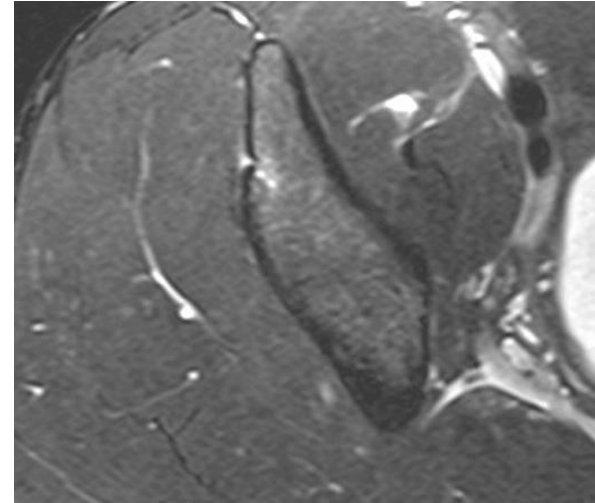

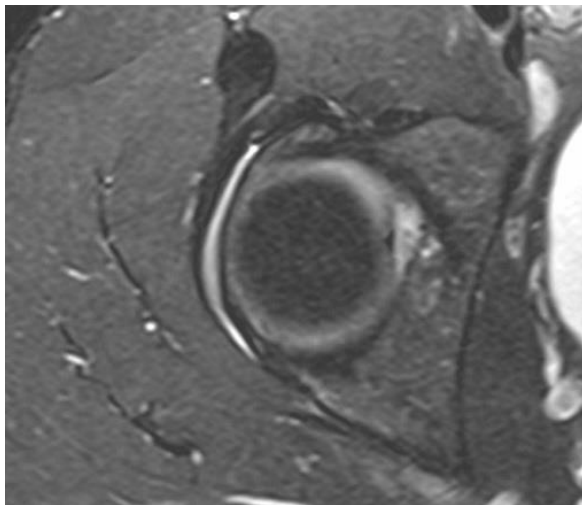

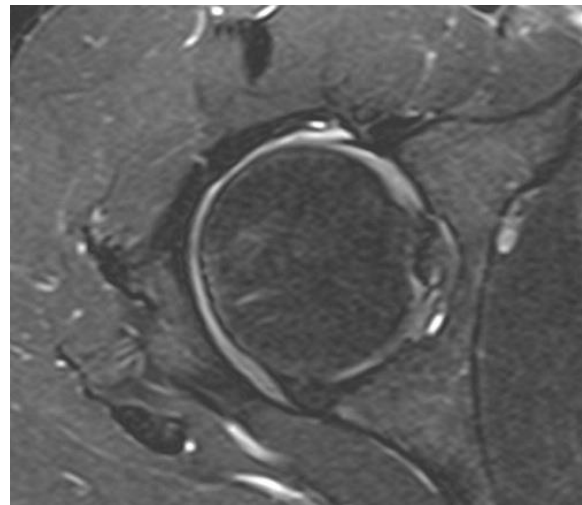

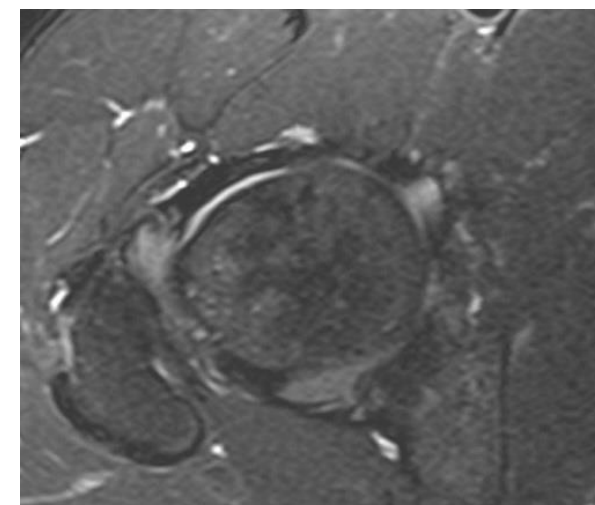

Caso 3 – Taekwondo

