mirror ostéolysis of the épiphyse and the metaphysis on both sides of the cartilage



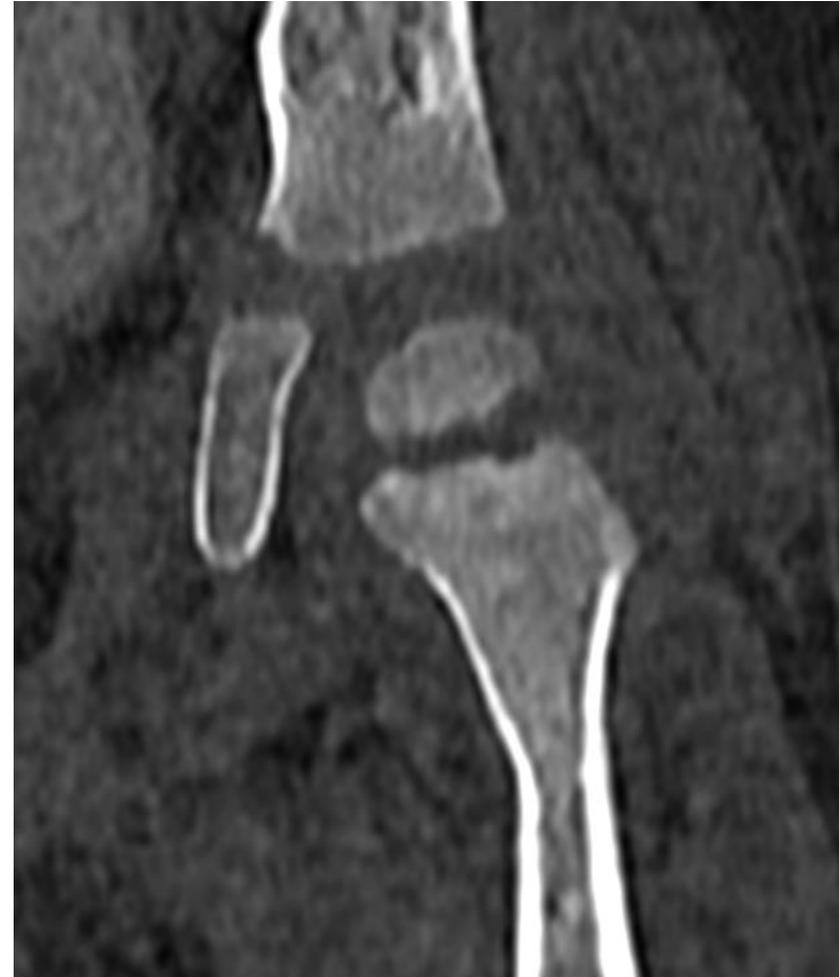

enlargement of the postérieur aspect of epiphyseal cartilage



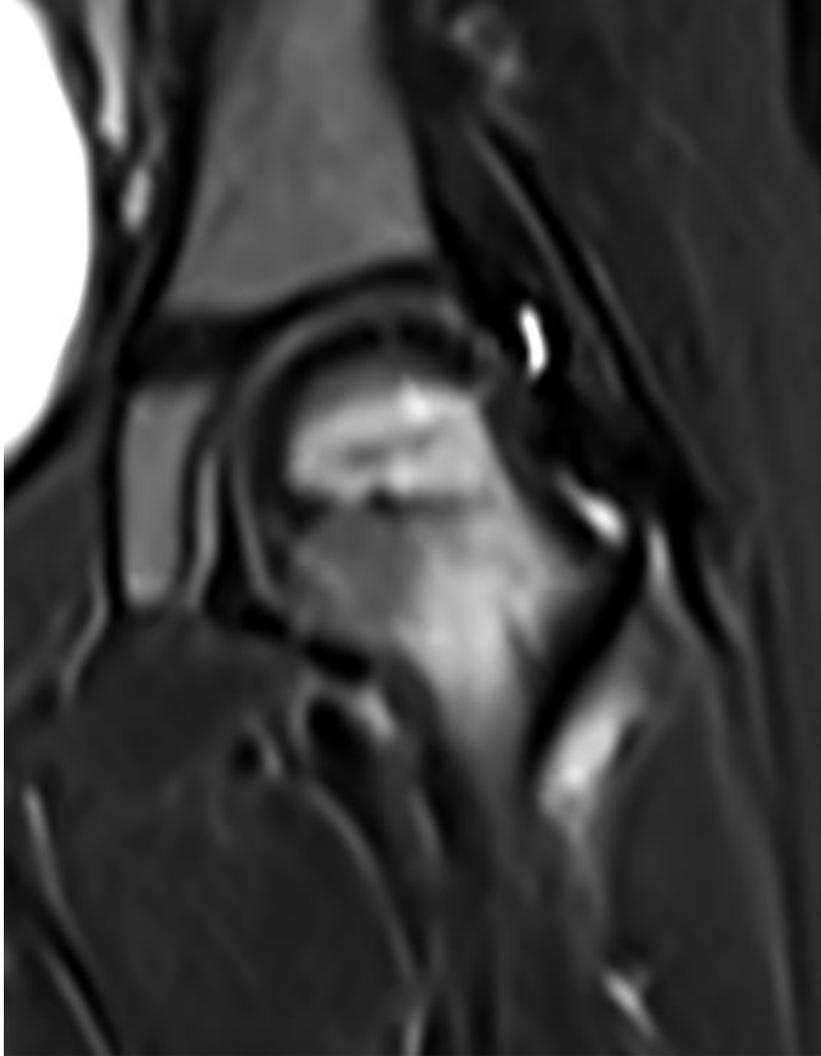

STIR: oedema



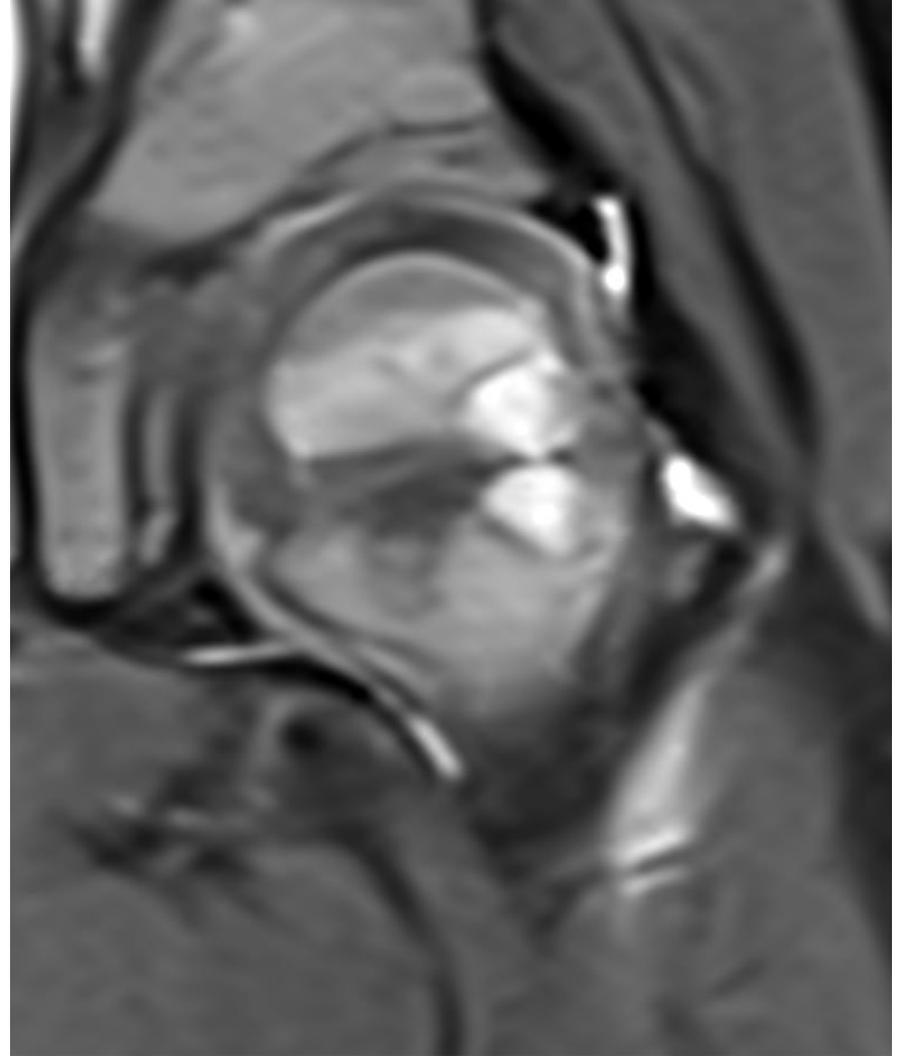

PD fs



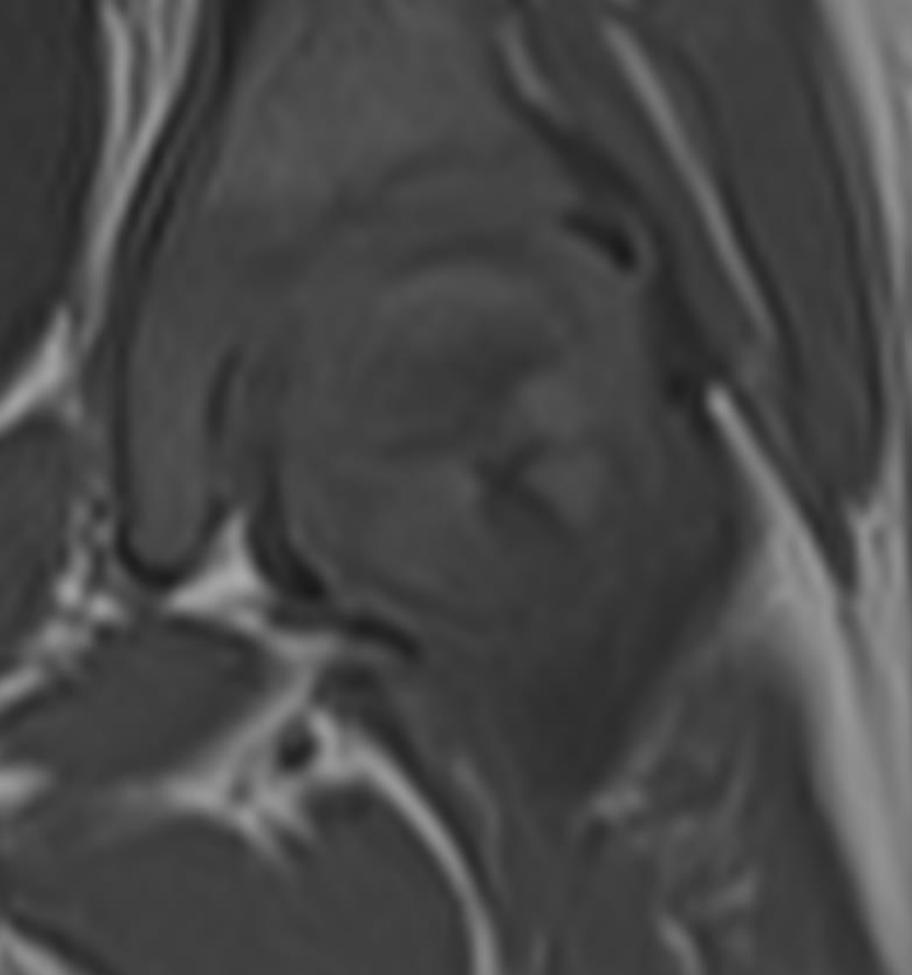

T1 without contrast



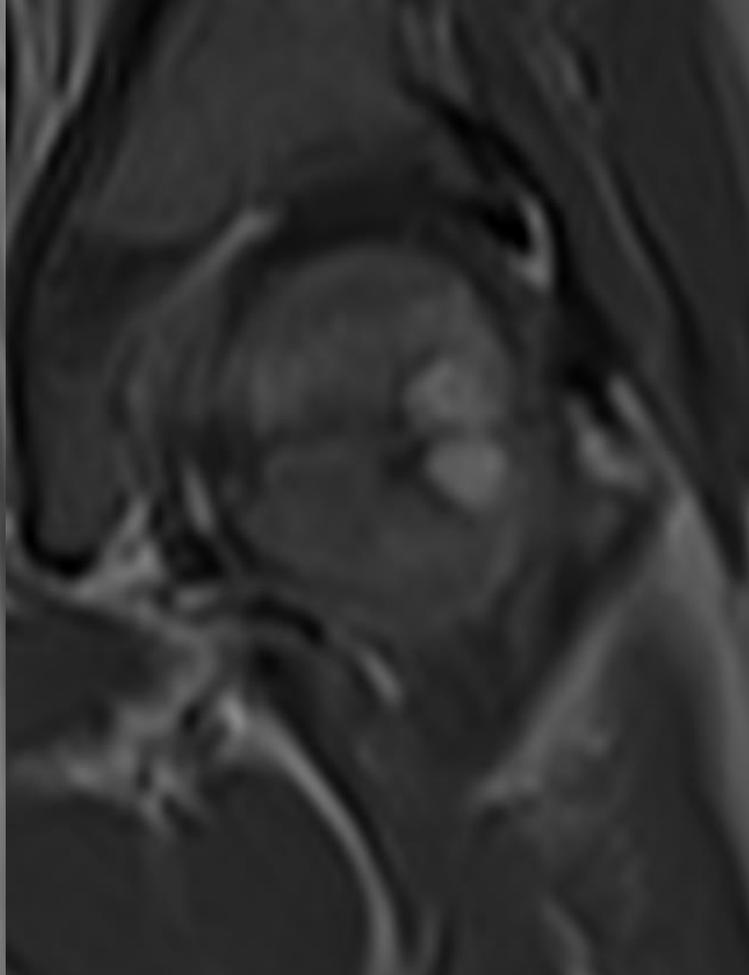

T1 with contrast



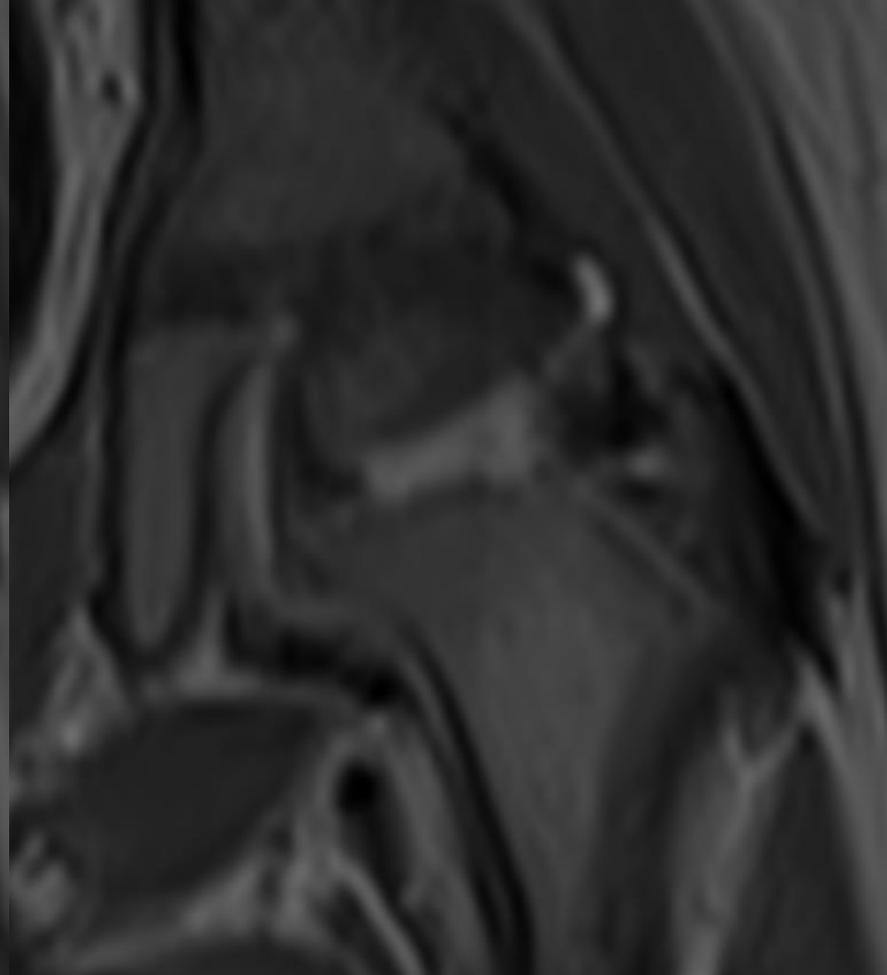

T1 with contrast : posterior aspect of the cartilage