# Annular ligament injuries

26-yr-old male with chronic Monteggia injury and annular ligament displaced anteriorly



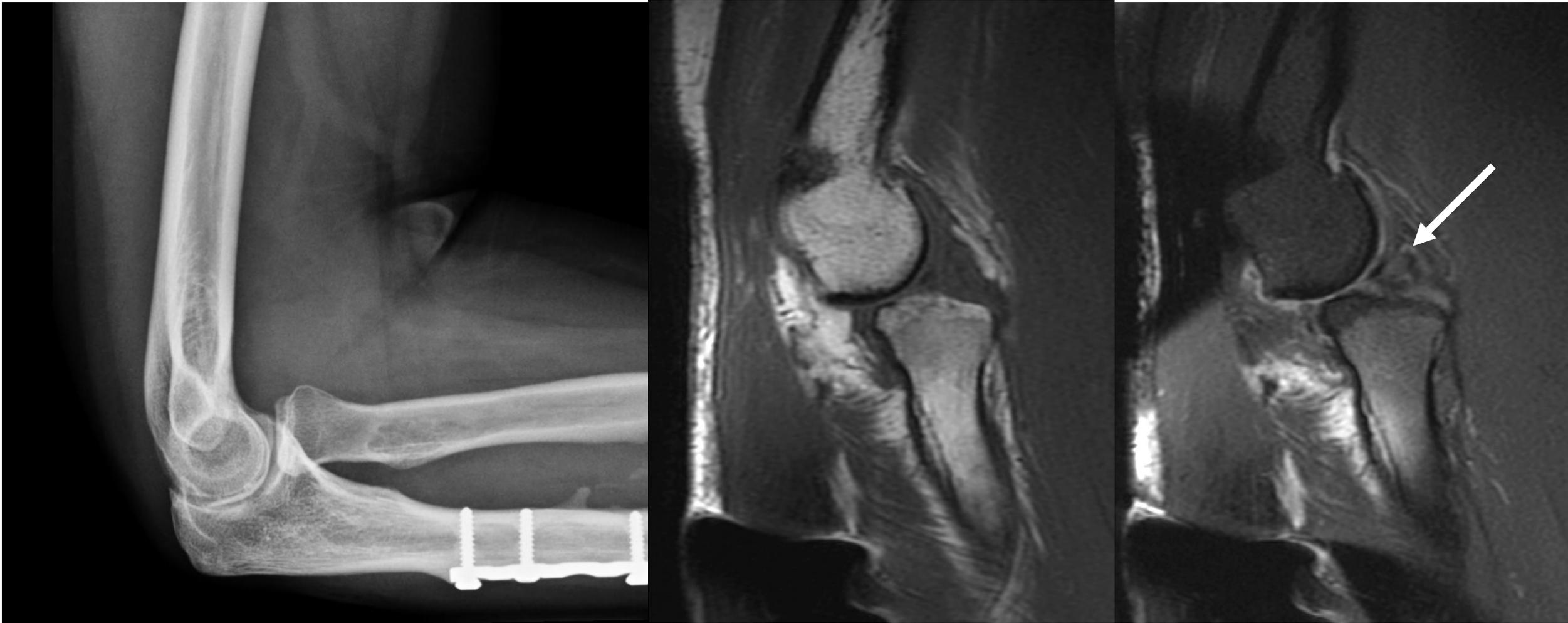

47-yr-old male with chronic Monteggia injury –  
interposed AL and brachialis tendon

