RAMP LESION PROGRESSION

Dr. Atul K. Taneja, MD, PhD

tanejamsk@gmail.com



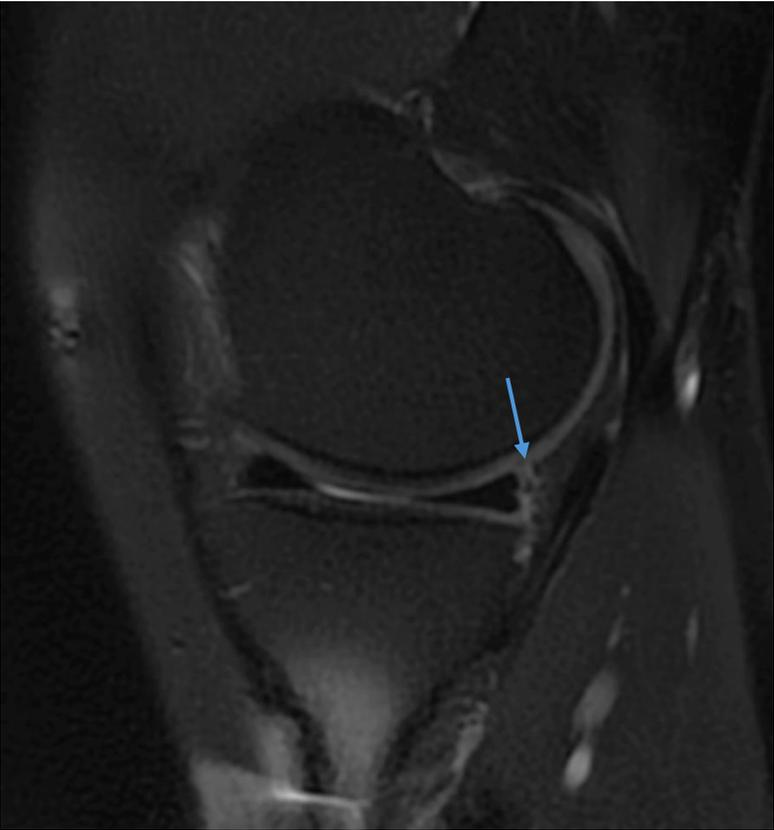

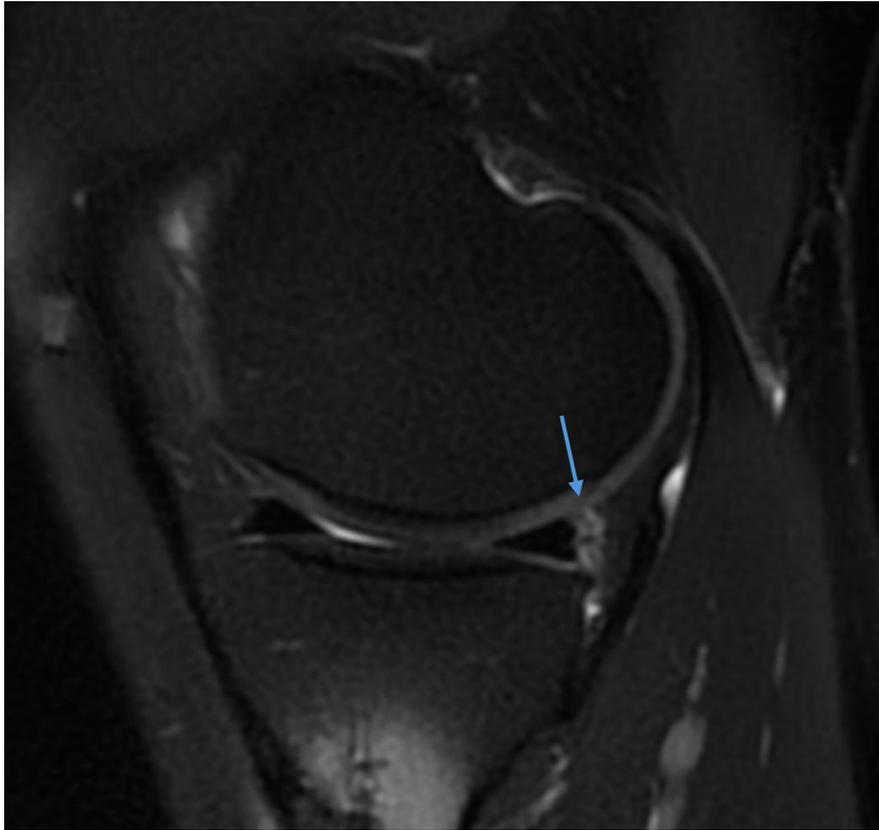

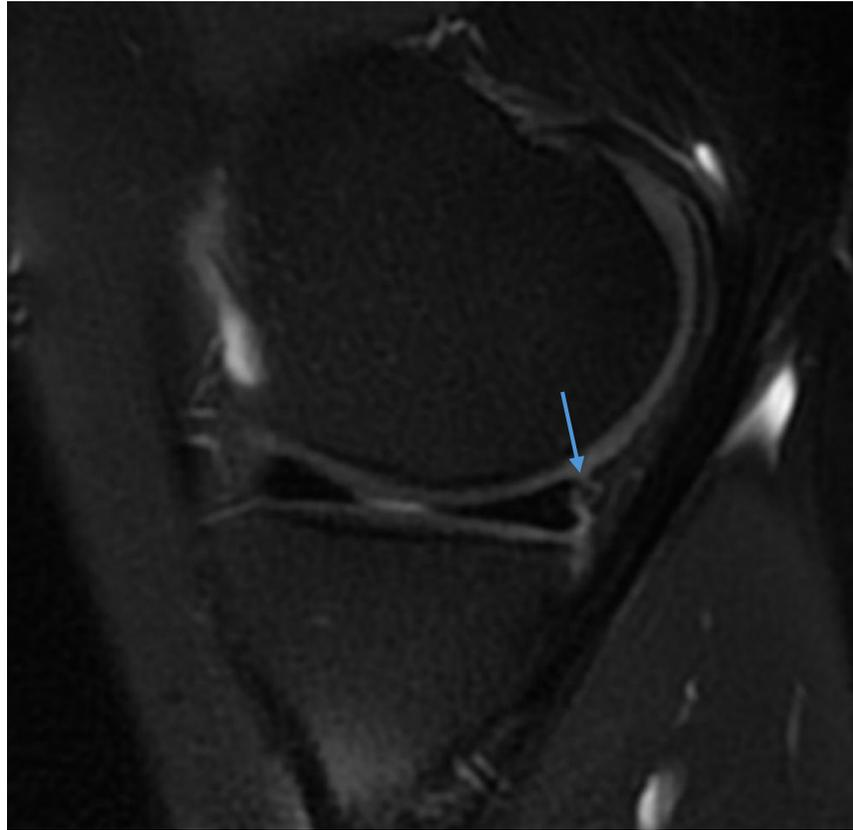

Dec/2024

ACL graft tear

Ramp type IV-B (meniscocapsular disruption)



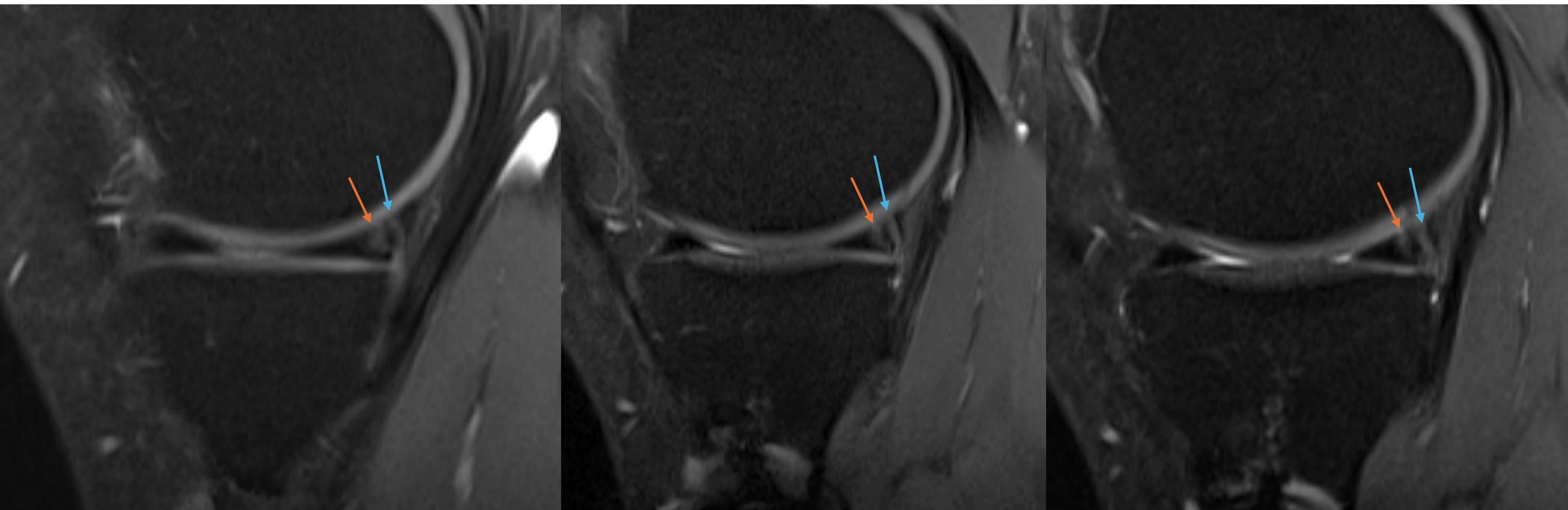

Aug/2025
ACL graft tear
Ramp type V (double tear)