

- 73 year old female
- subcutaneous soft-tissue tumor at the heel
- prominent calcification on xray
- no pain
- known cutaneous wart since 20 years at this location
- Dx?

R
ces



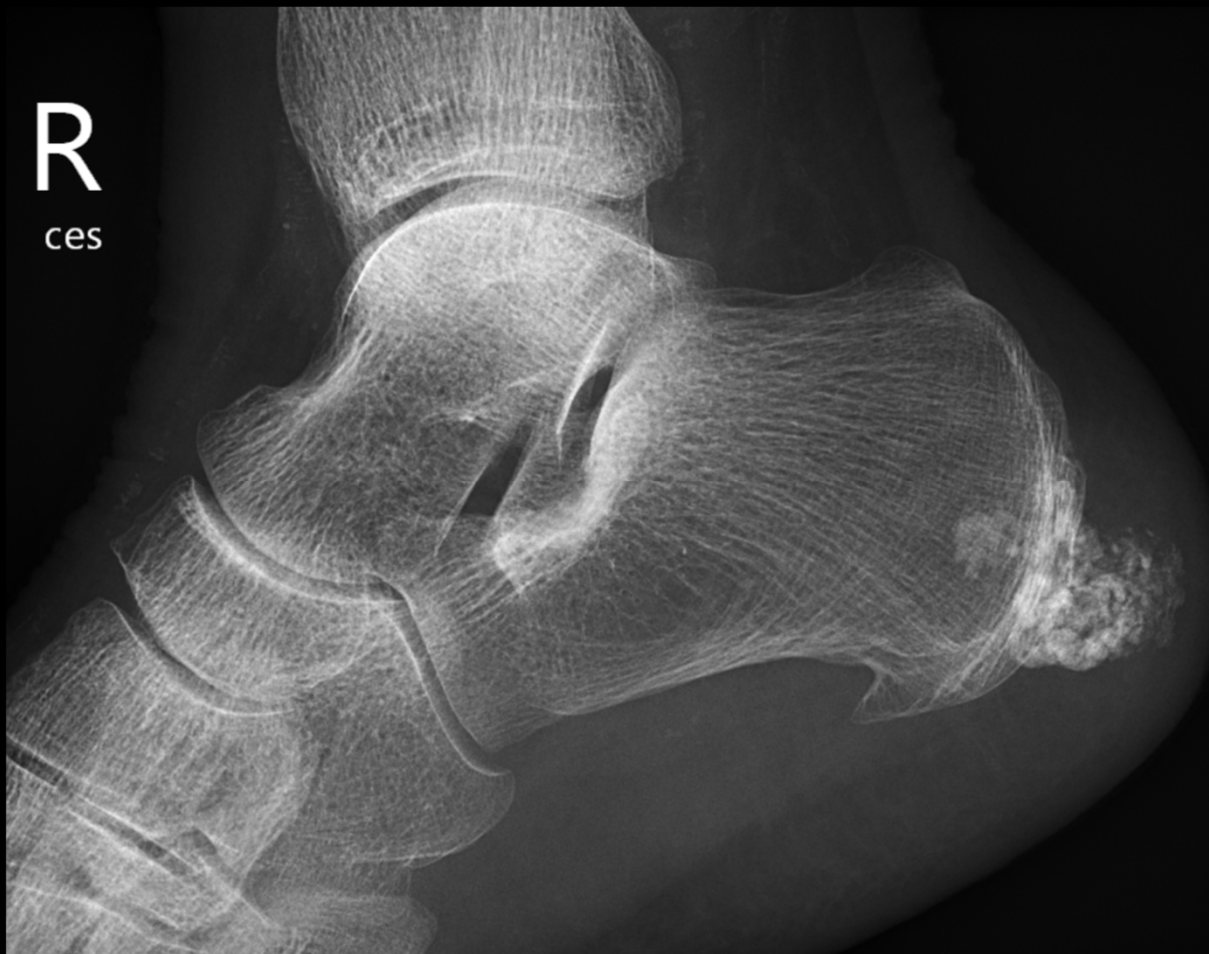

axial

R



