

- 65 year old male with longstanding history of leg mass with increasing pain and increase in size over the last 3-4-5 years
- Remote history of trauma 12 years ago with ACL, MCL and posterolateral corner reconstruction. Left lower leg “looked larger than right” since then
- No weight loss, no metastases on CT AP



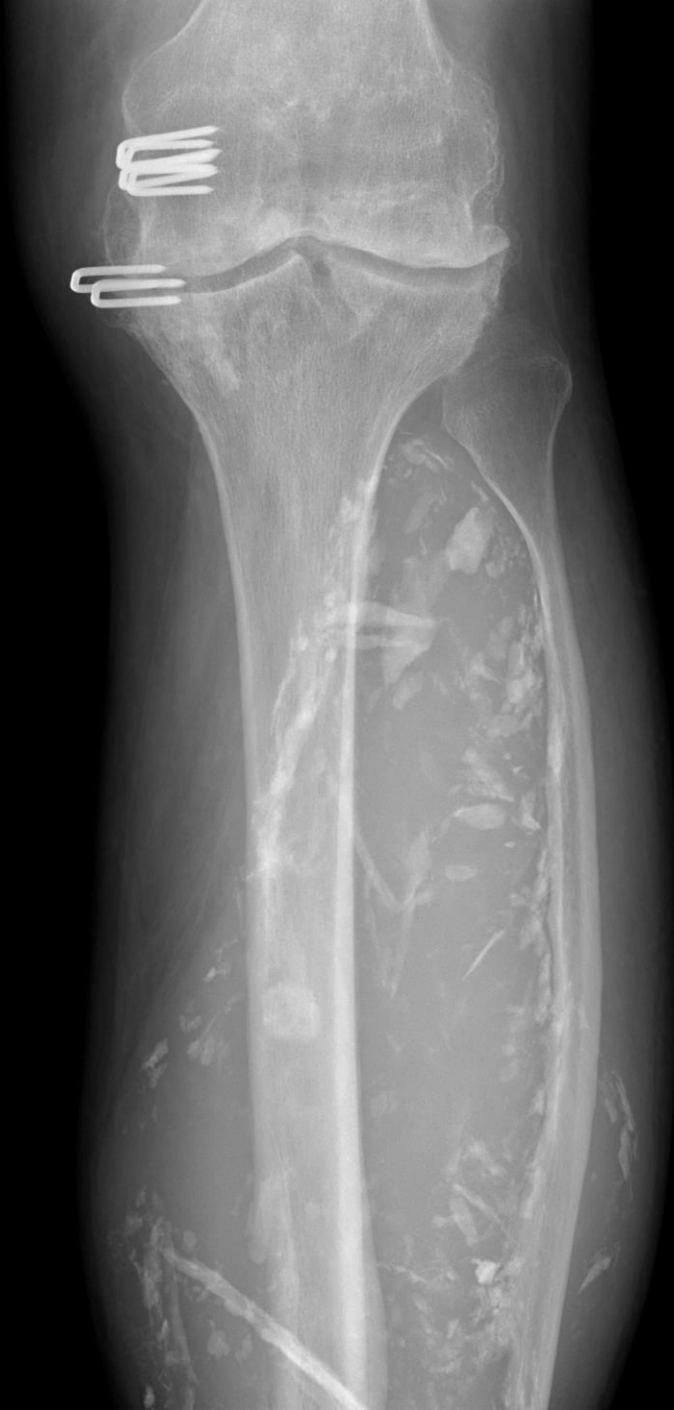

L

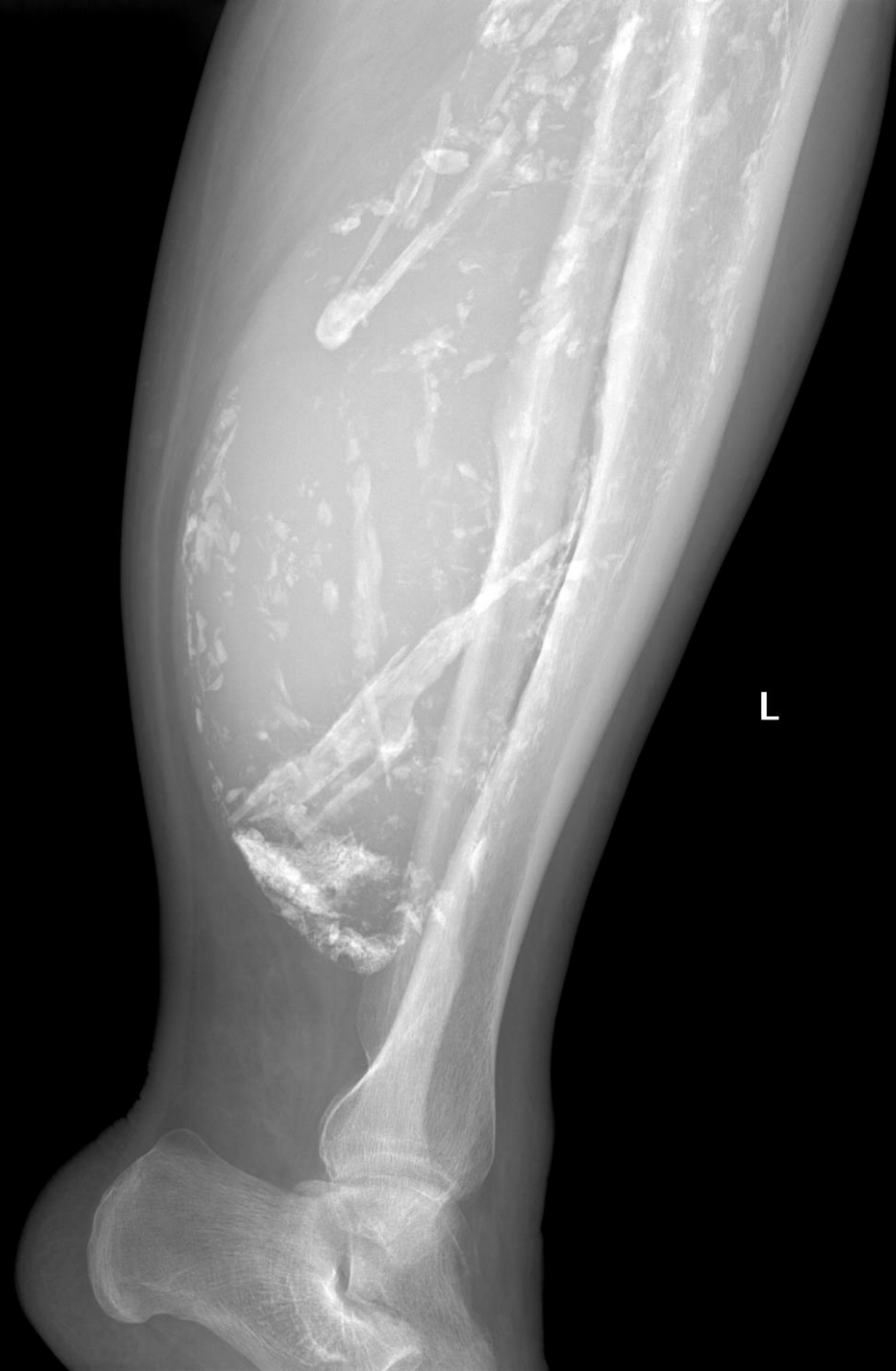

L

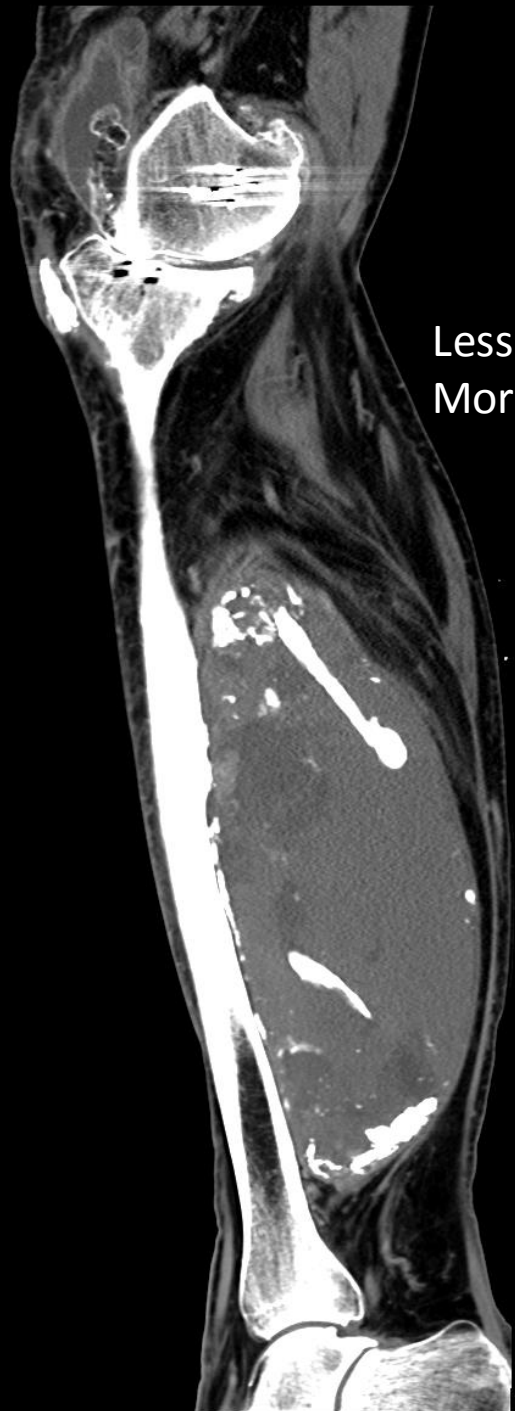

Less dense HU 40ish  
More dense - 50-70

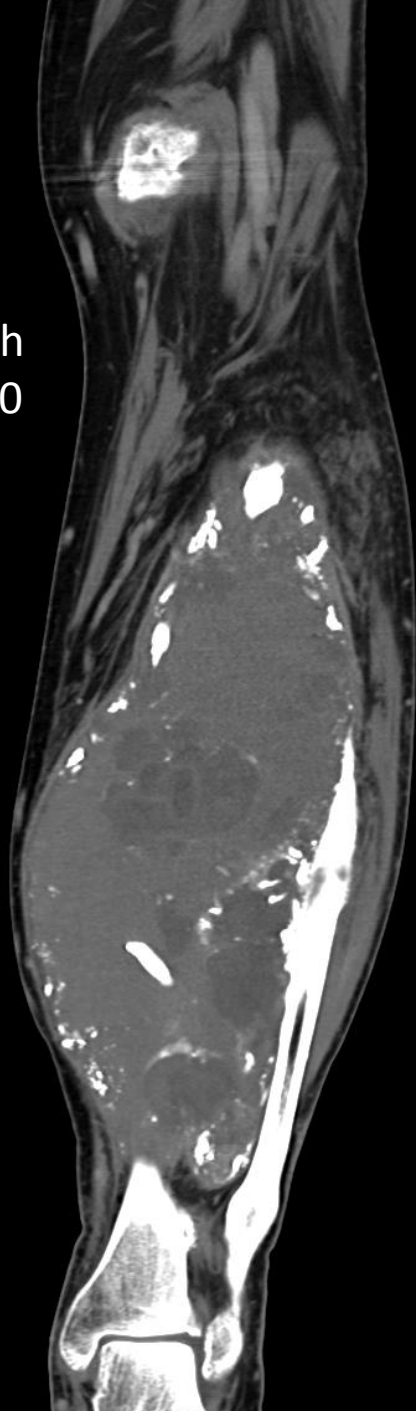

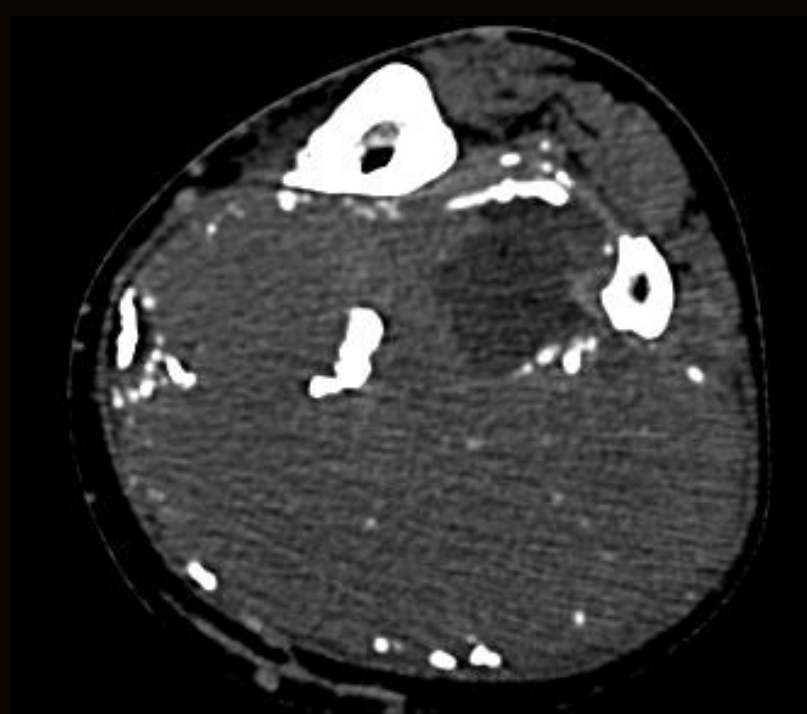

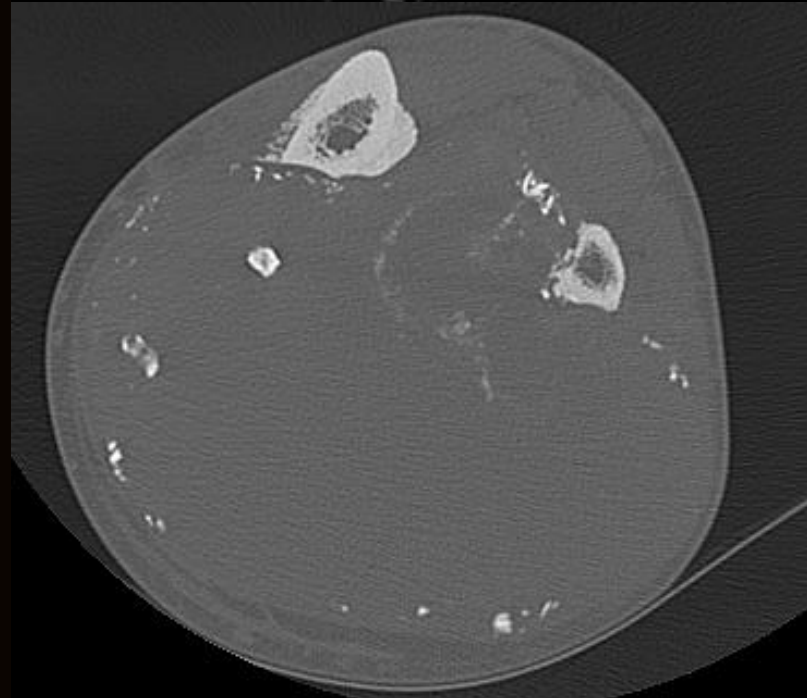

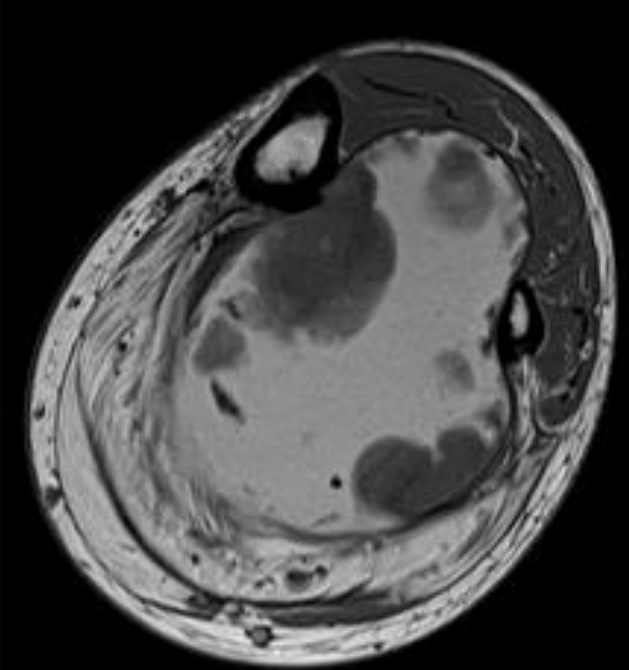

**T1**



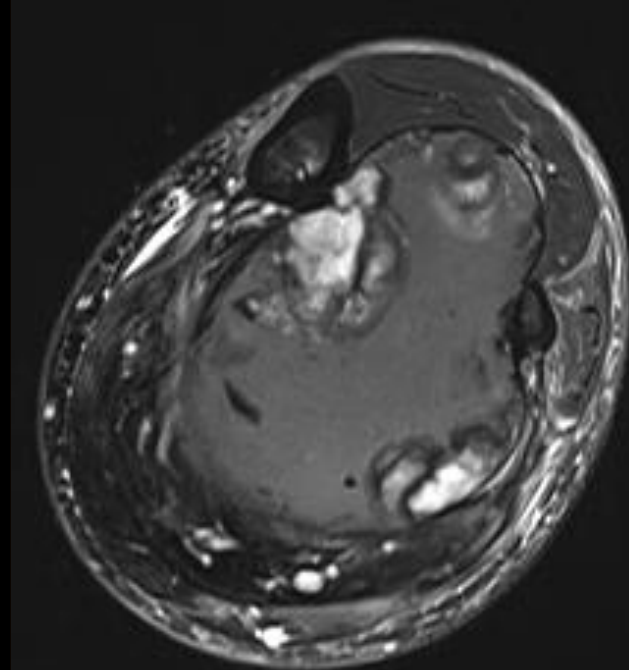

**T2FS**



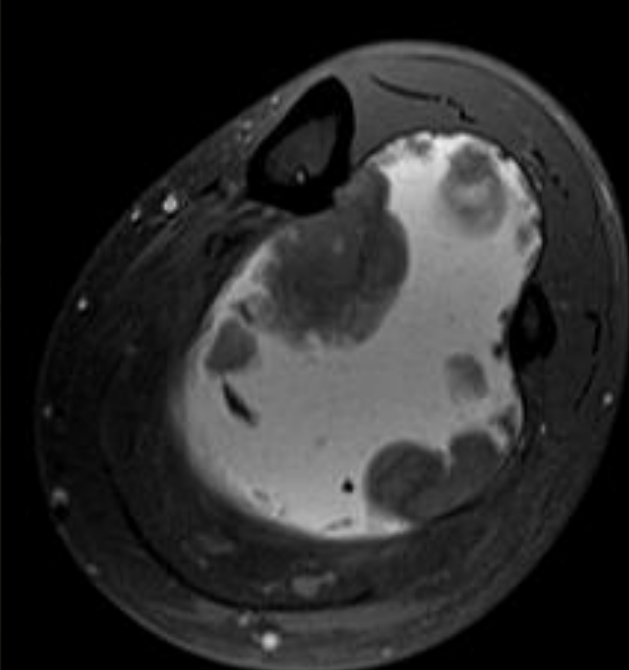

**T1FS pre**



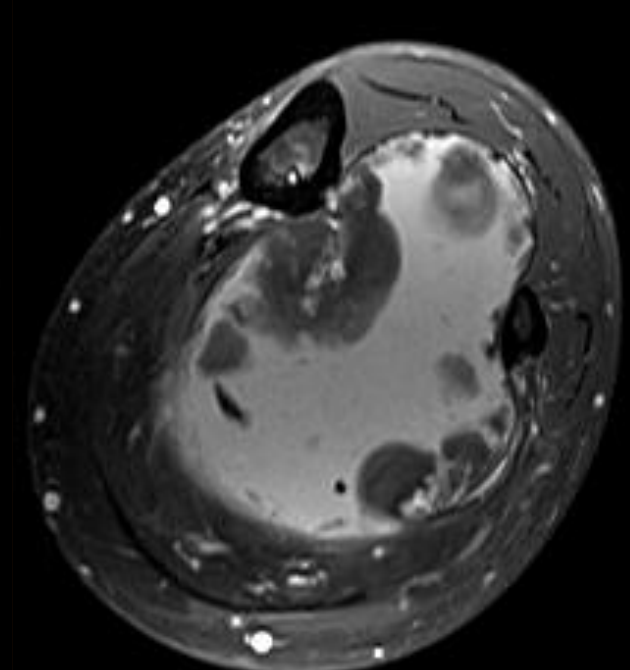

**T1FS post**



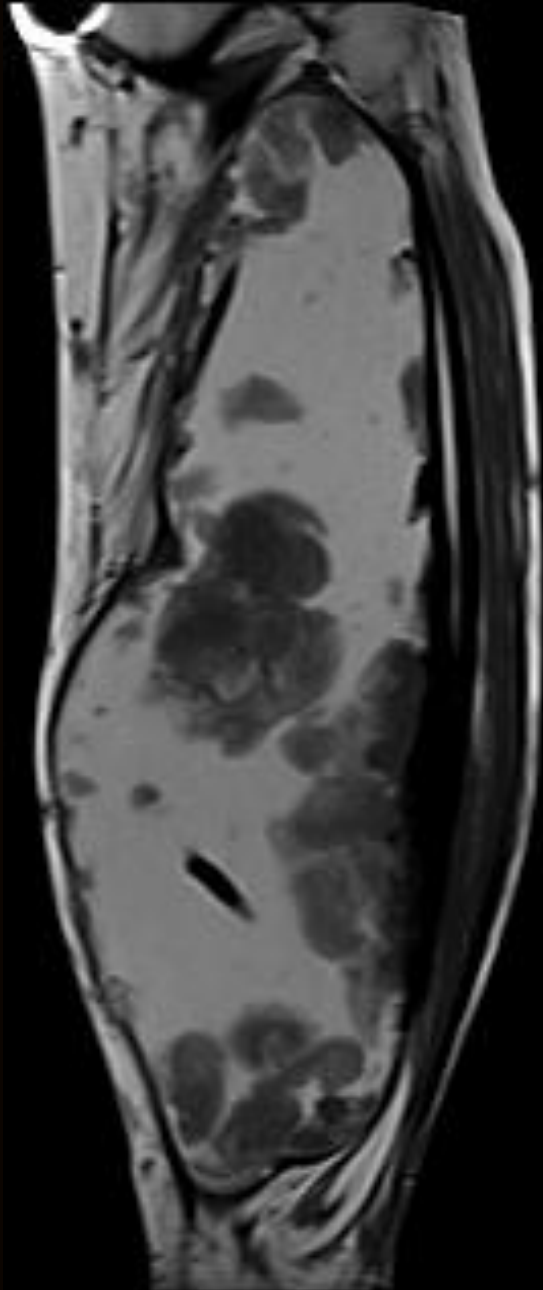

**T1**



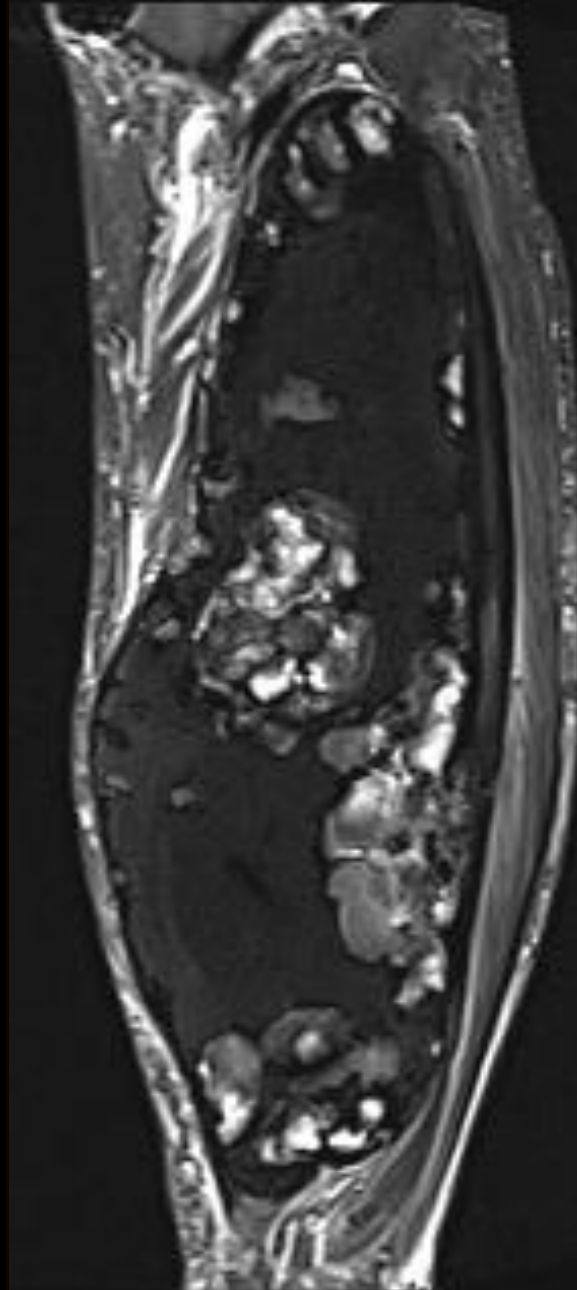

**STIR**



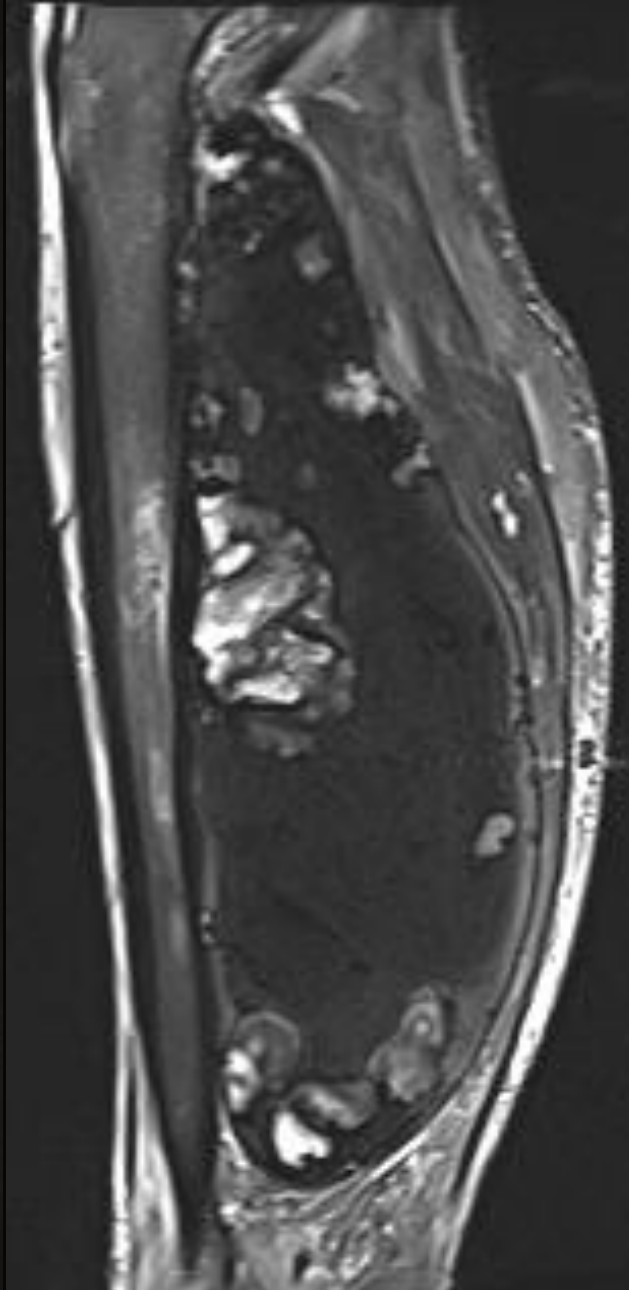

**STIR**



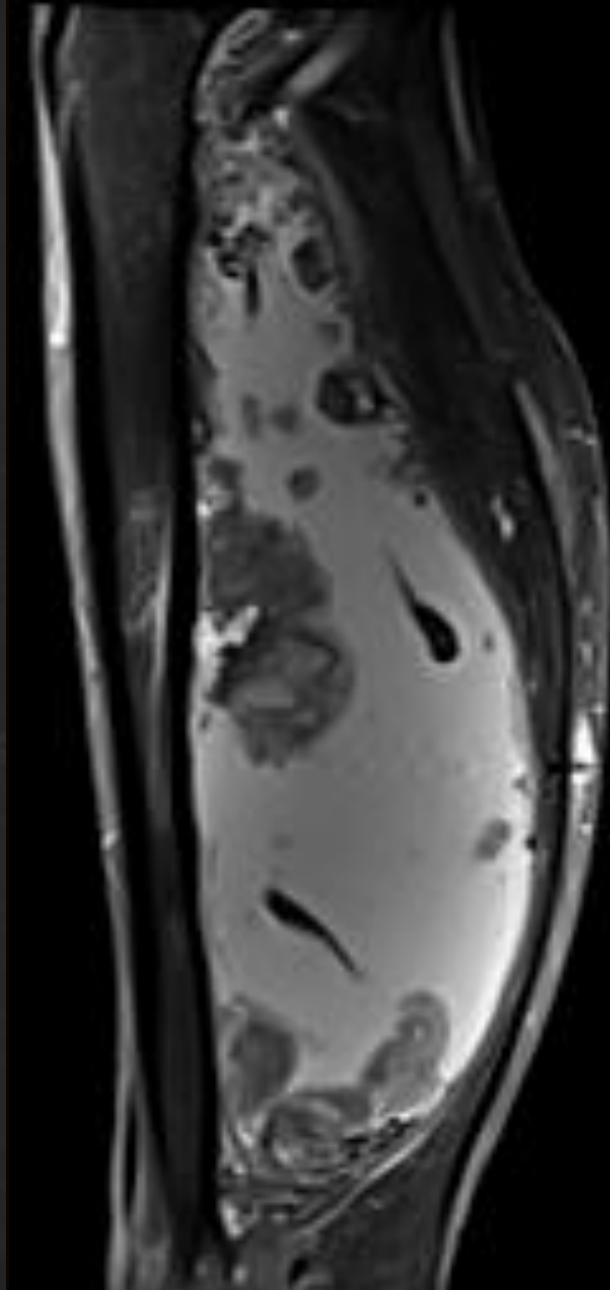

**T1FS post**