

19/M

Both finger mass without
pain for 3 months

L





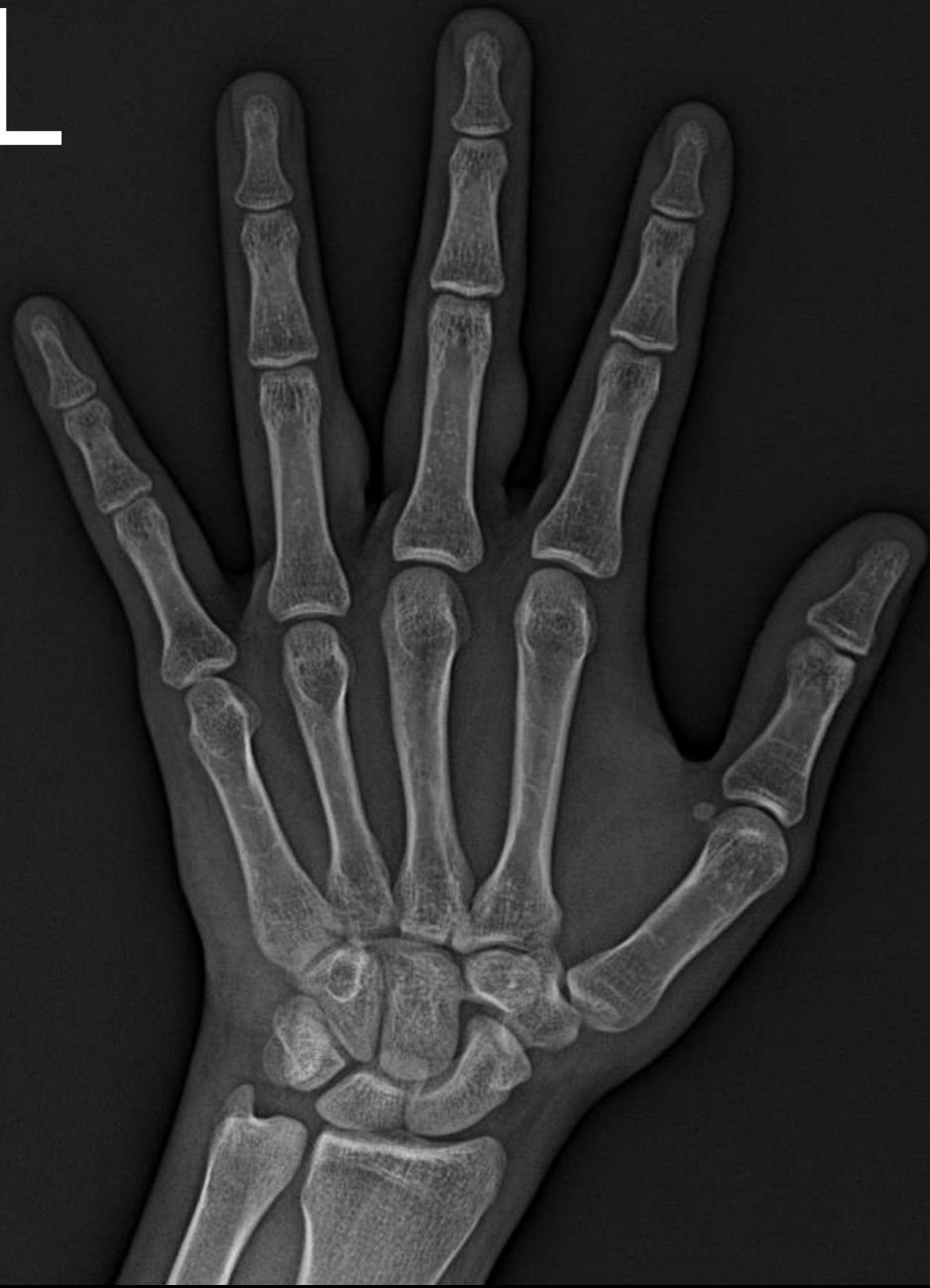

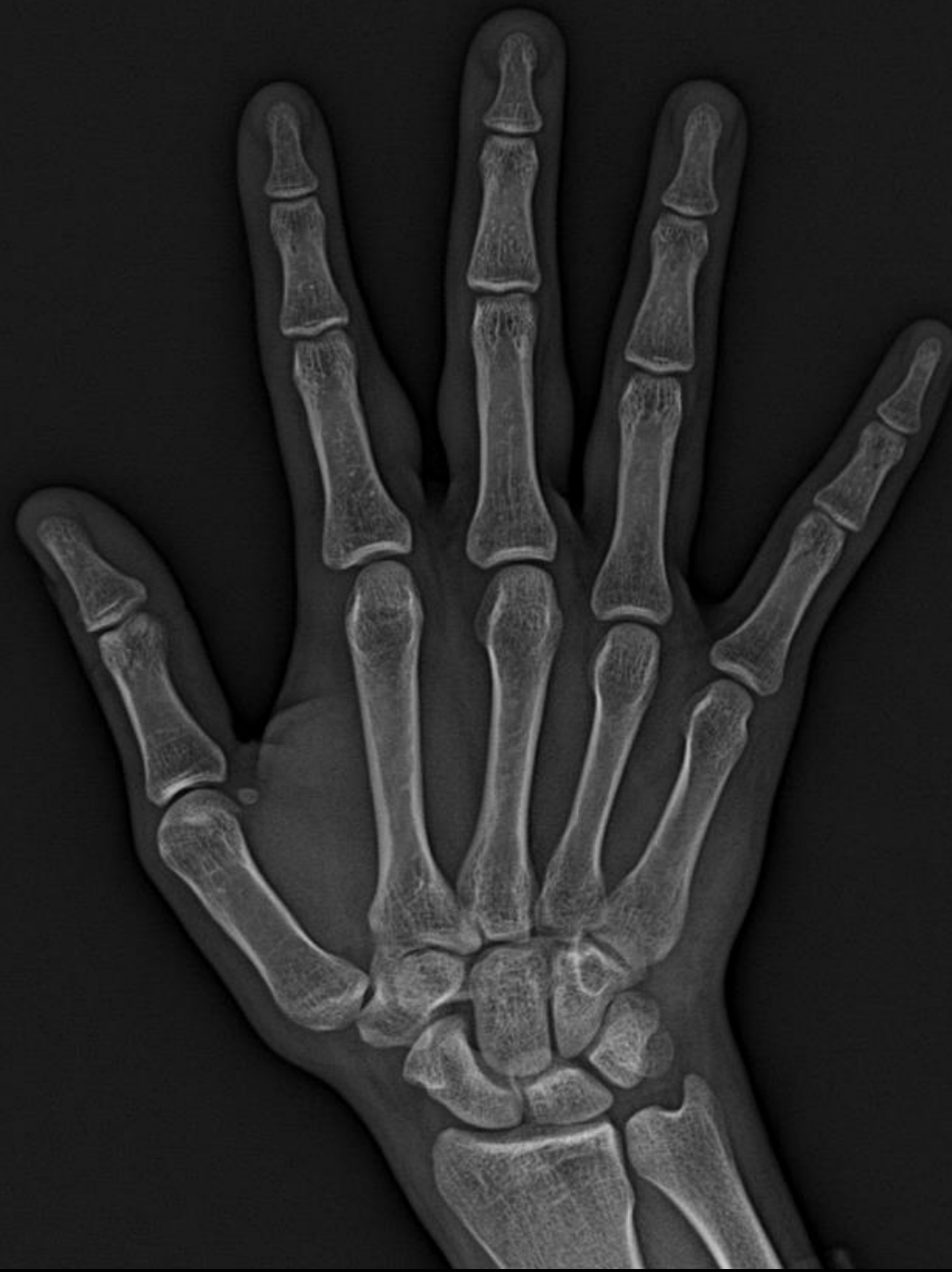

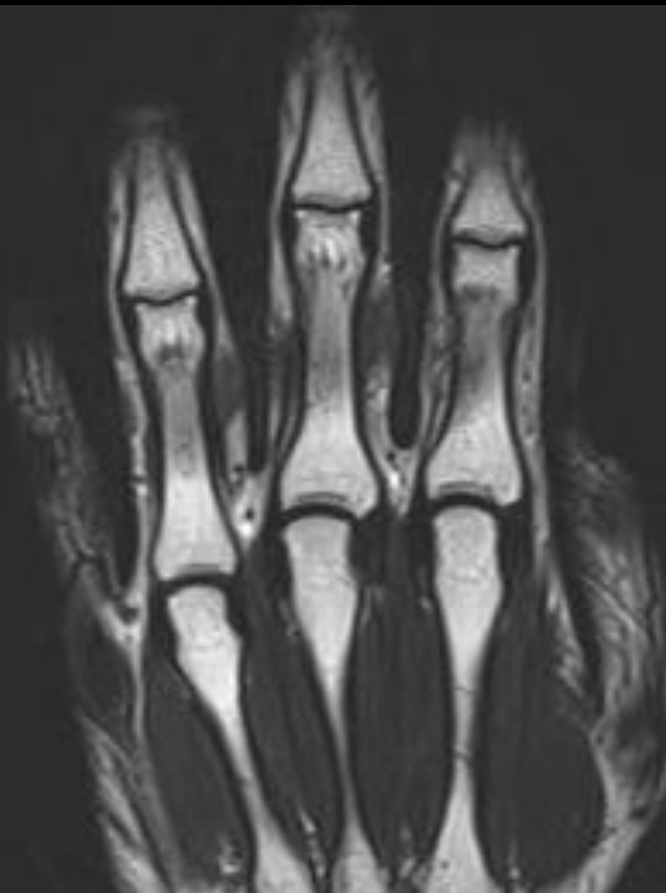

T2



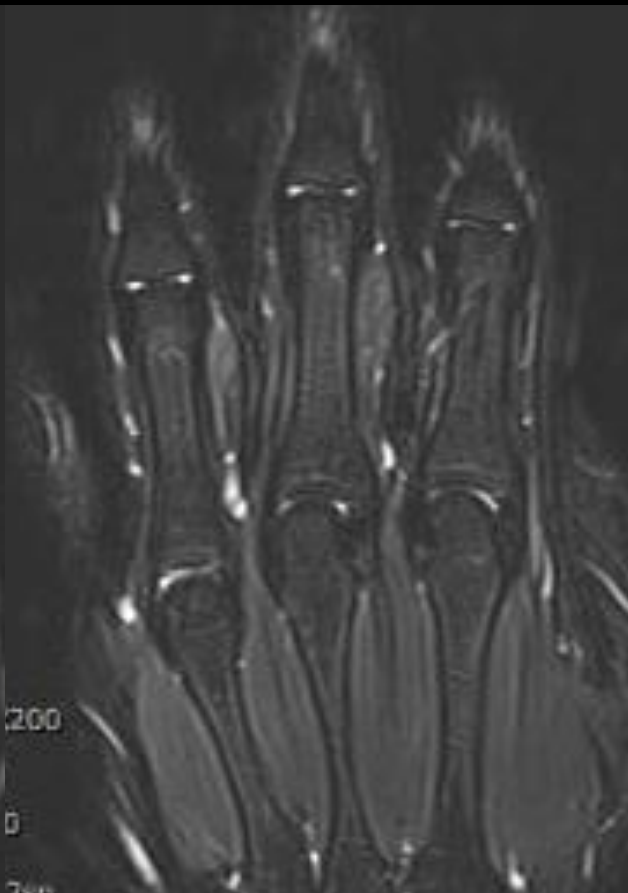

T2 FS



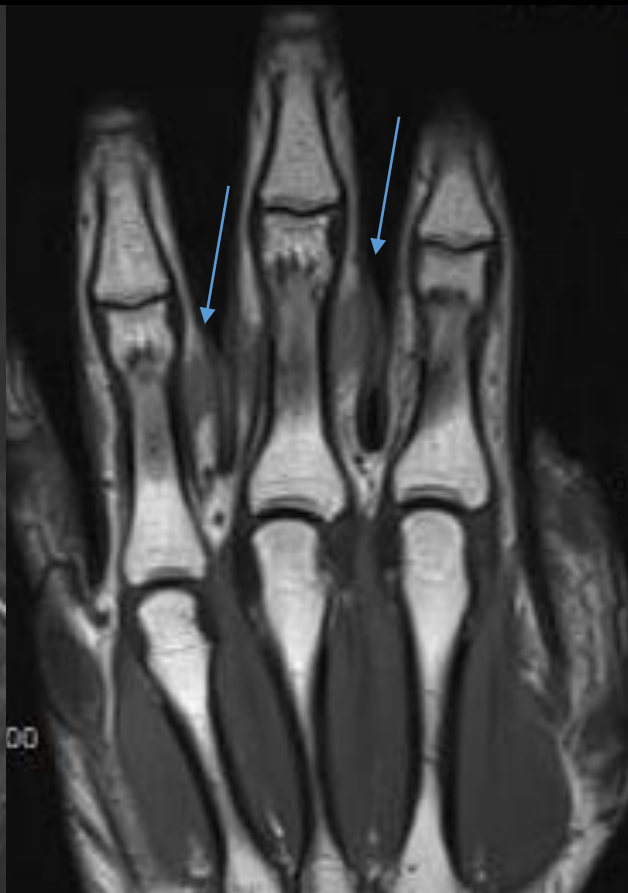

T1



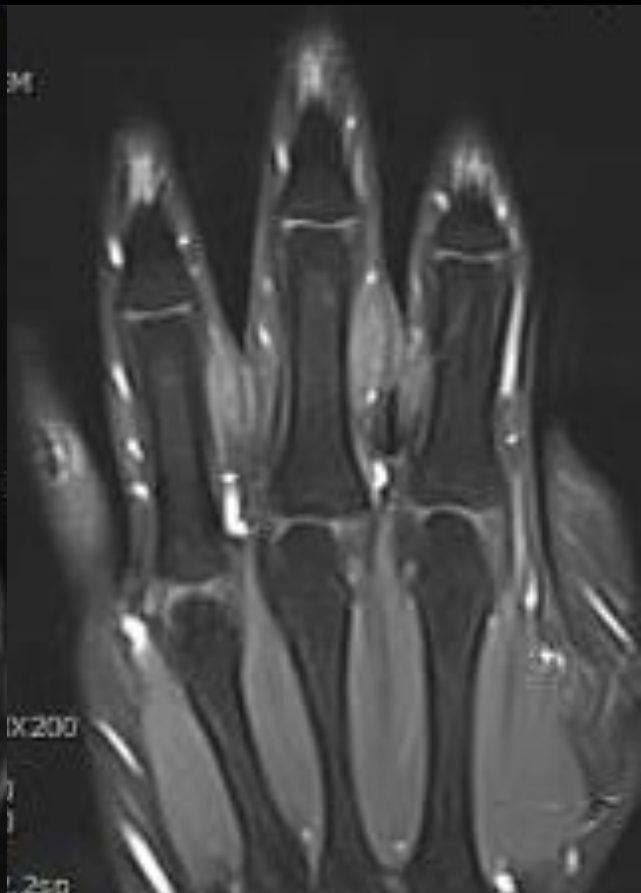

T1 C+



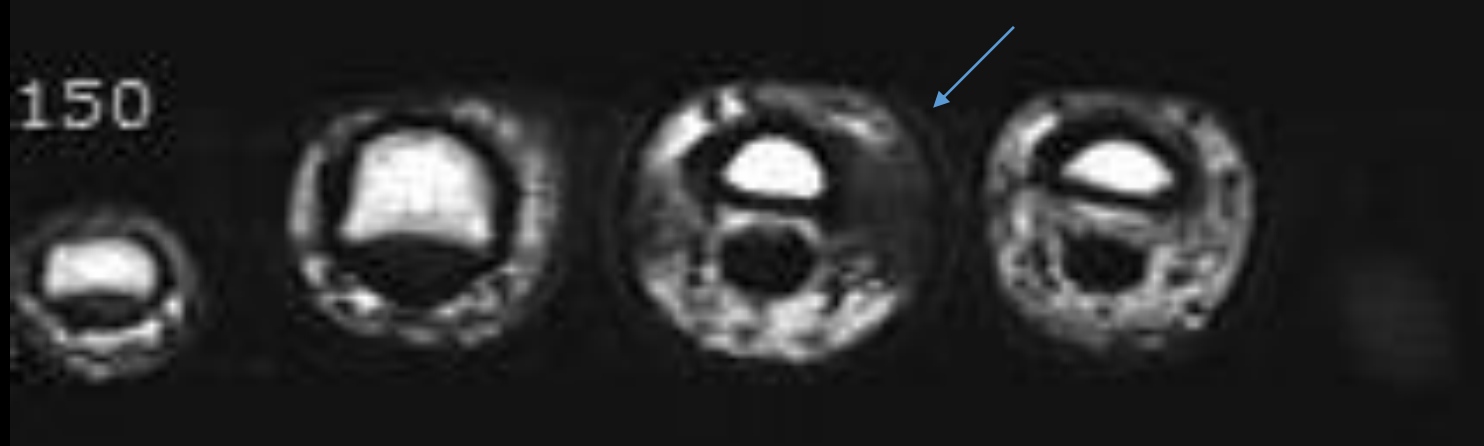

T2



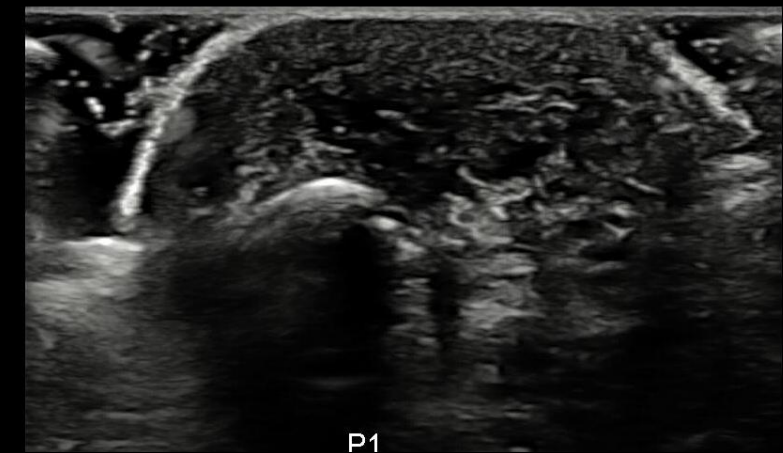

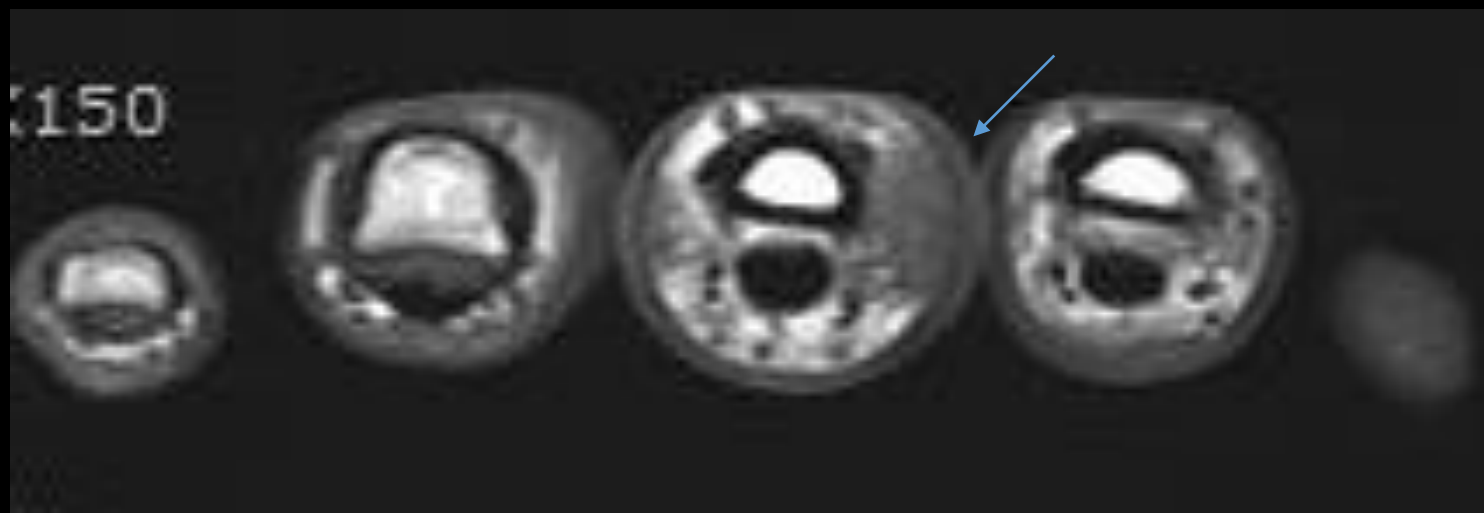

T1



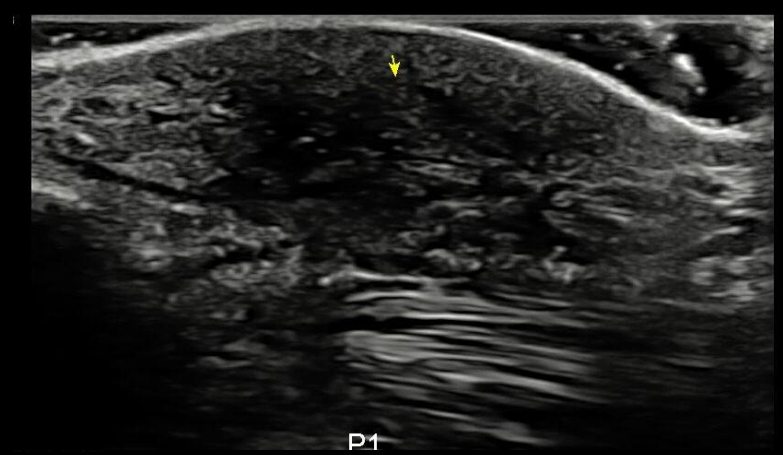

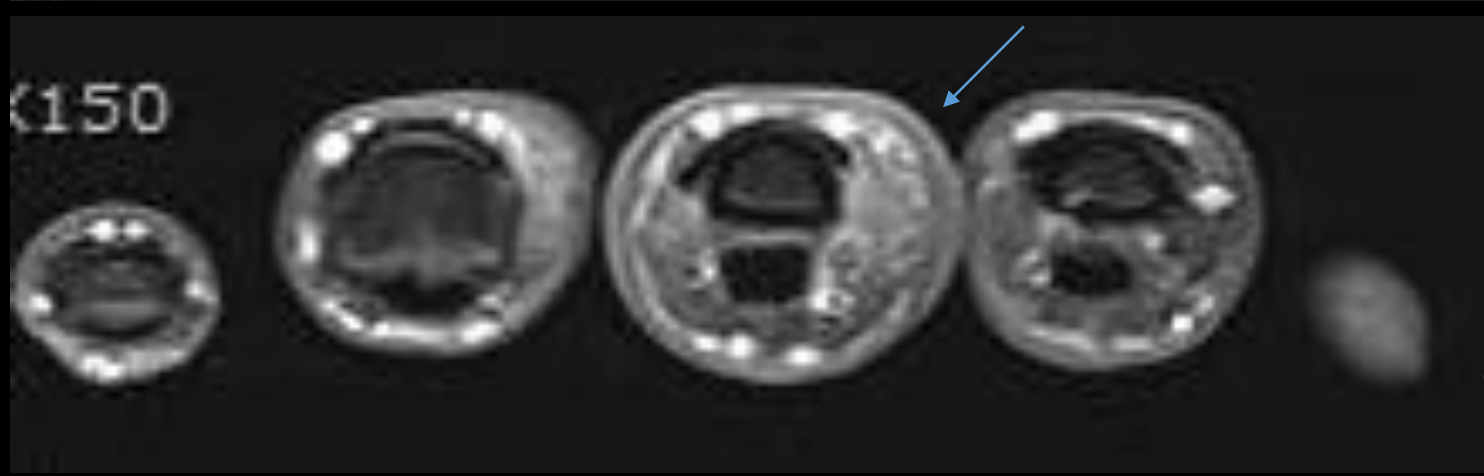

T1 C+



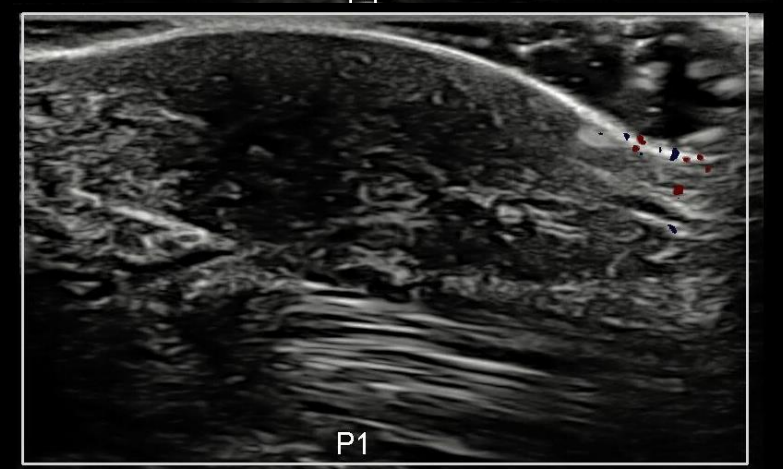

DOB:20
-2.5
cm/s