- 53 yr, lady, 8 yrs ago diagnosed as breast cancer, later on with bone metastases,
- Recent both knee pain,
- Medications include Faslodex estrogen rec blocker & Zometa - biphosphanate

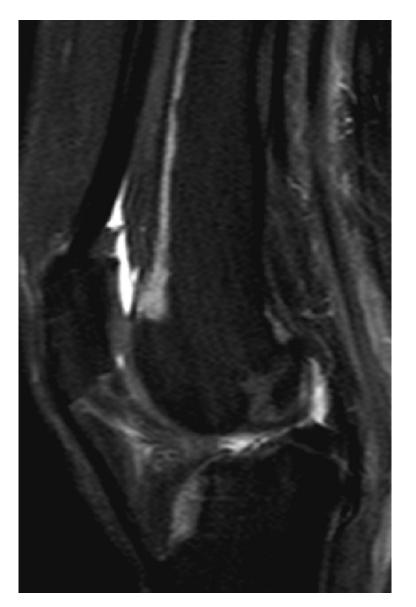

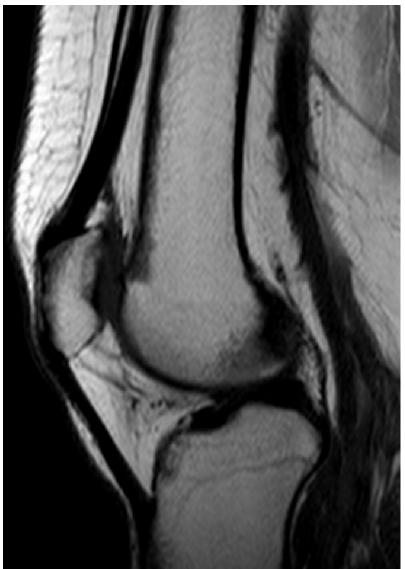

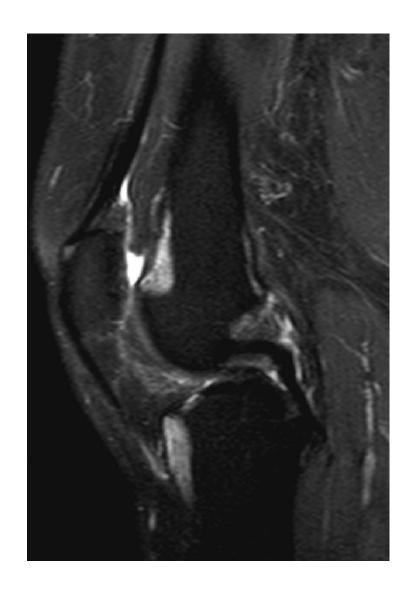

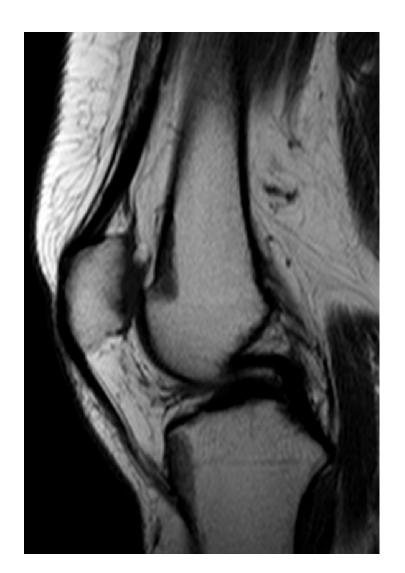

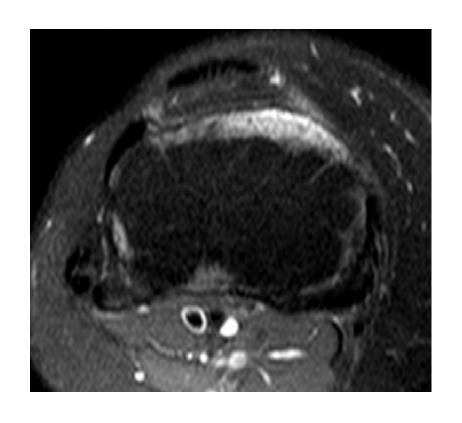

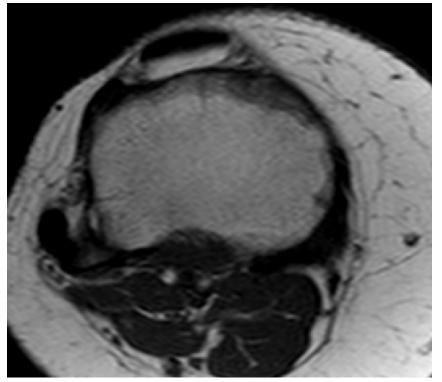

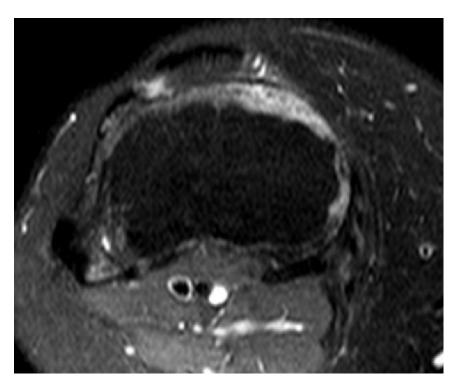

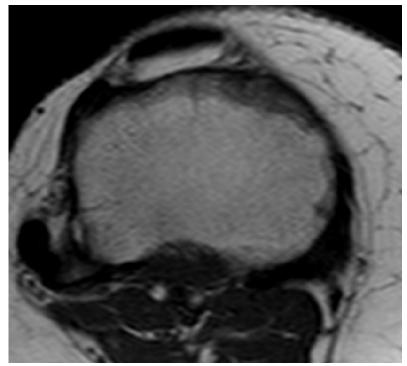

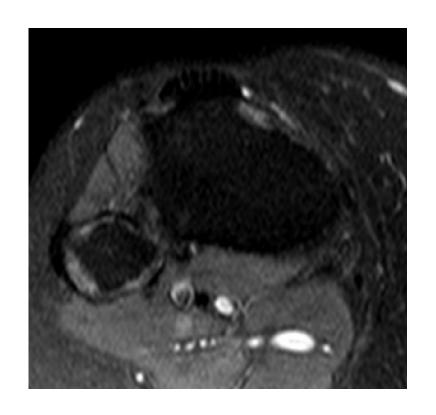

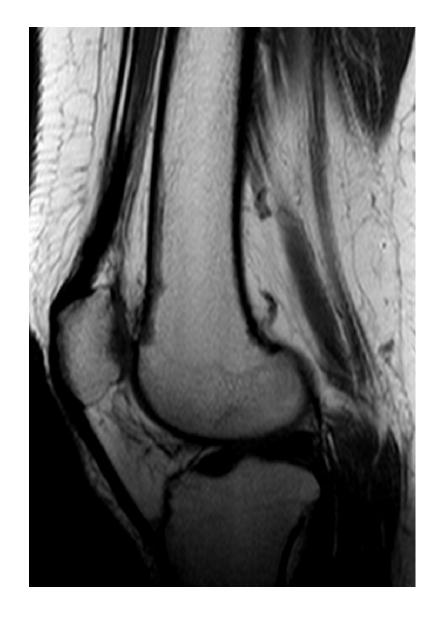

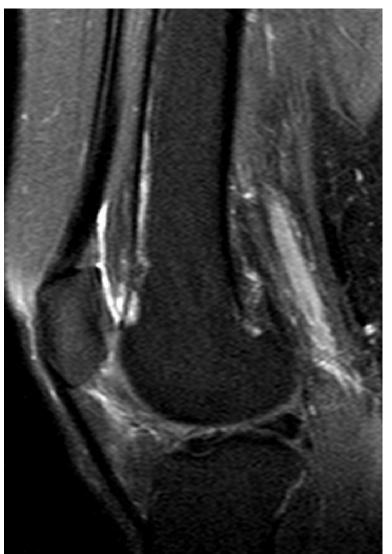

Other knee

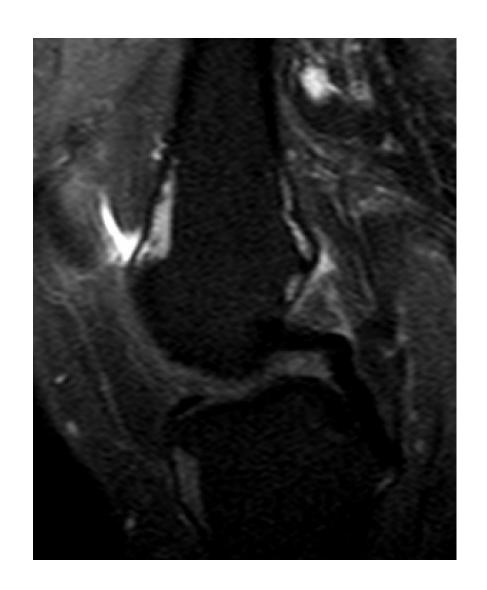

Other knee

- Subcortical, almost circumferential intensity change on femur, tibia and fibula, both knees,
- The appearance is almost the same as compared to 2 months ago images,
- Osteoporosis? Therapy induced changes? relevance with pain?

Thank you, Hatice Tuba Sanal