

- A 9-year-old female with one-year foot pain (she has been doing Taekwondo for 2 years without significant injury.)
- No underlying medical history

R

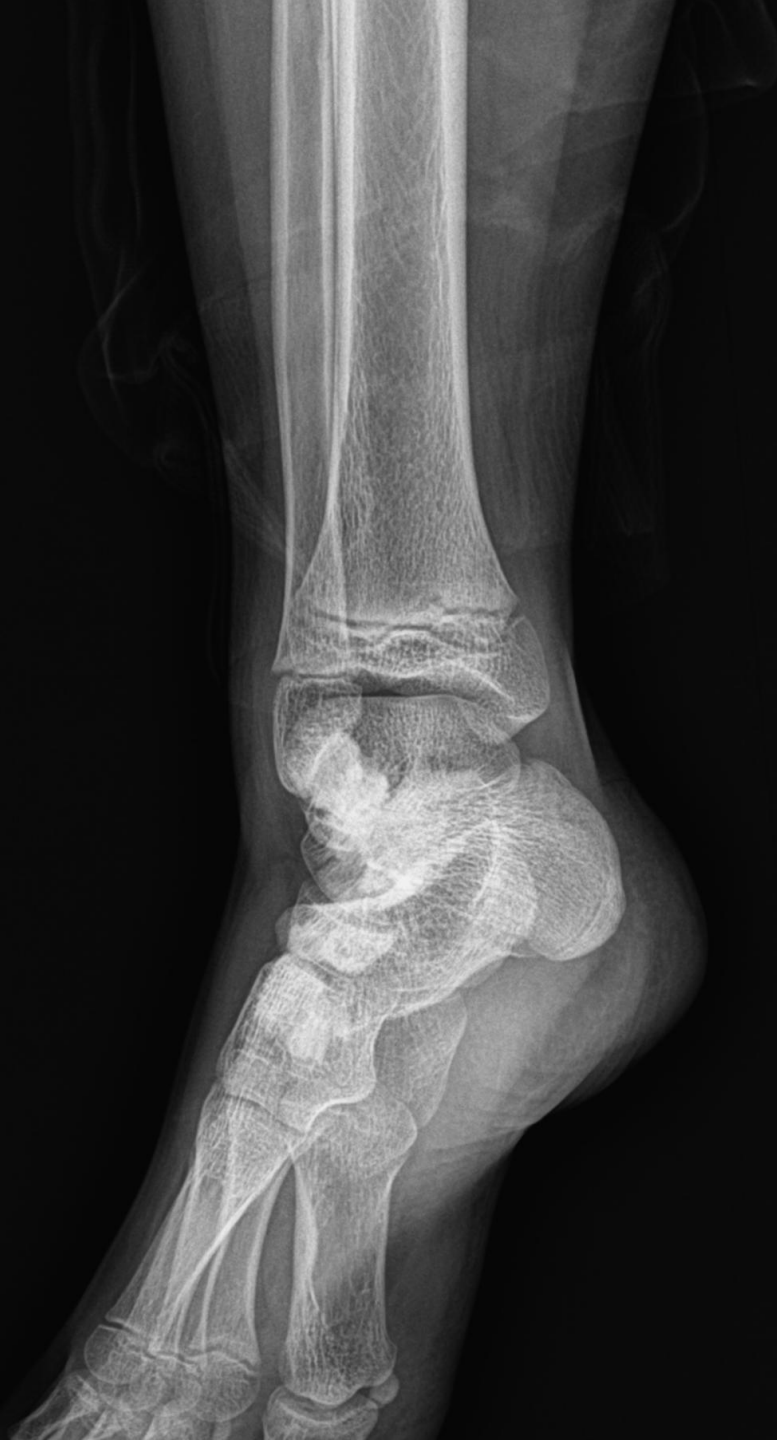

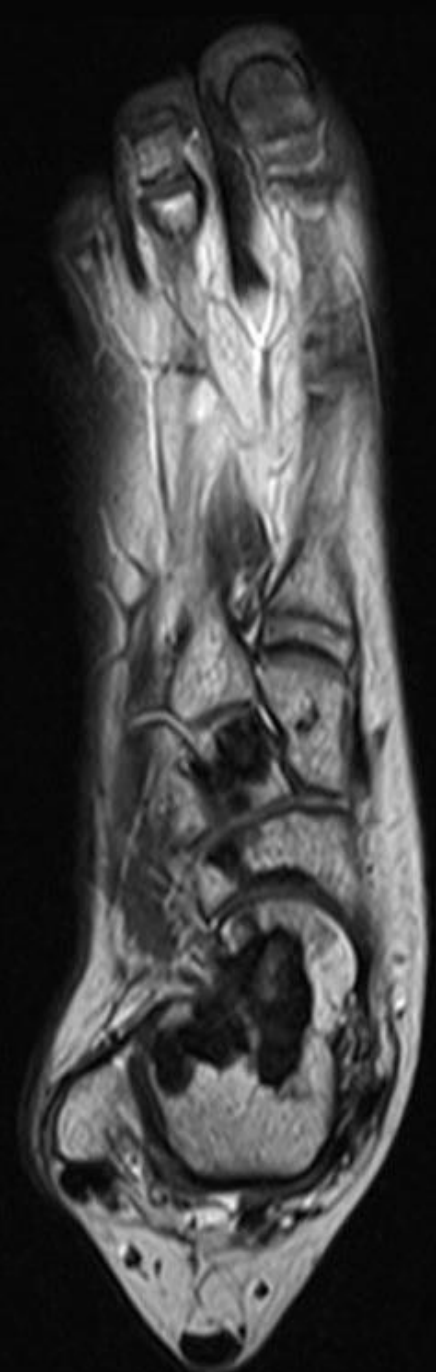

T2 in phase



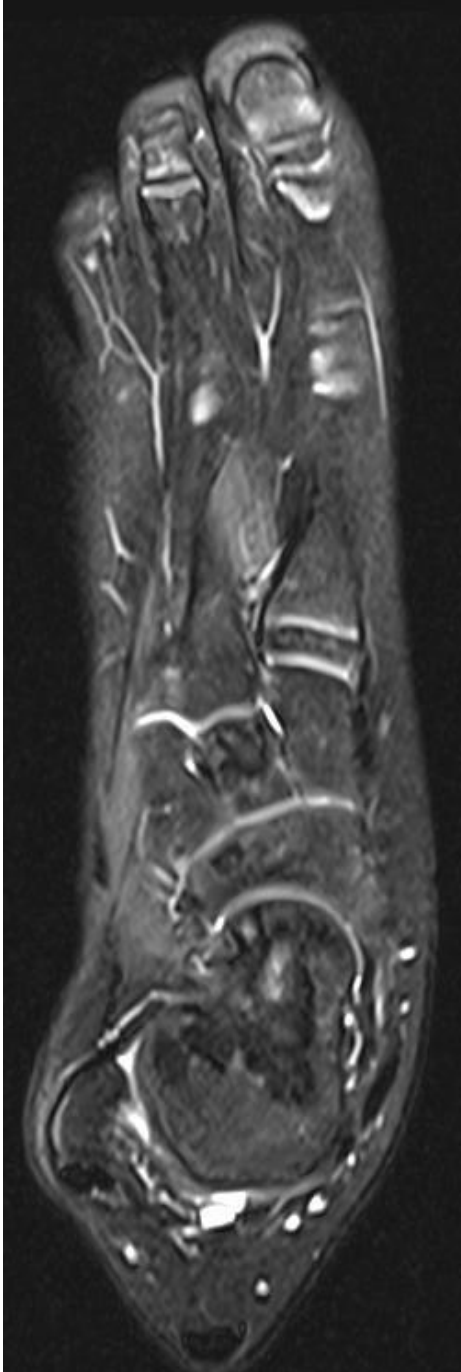

T2 water



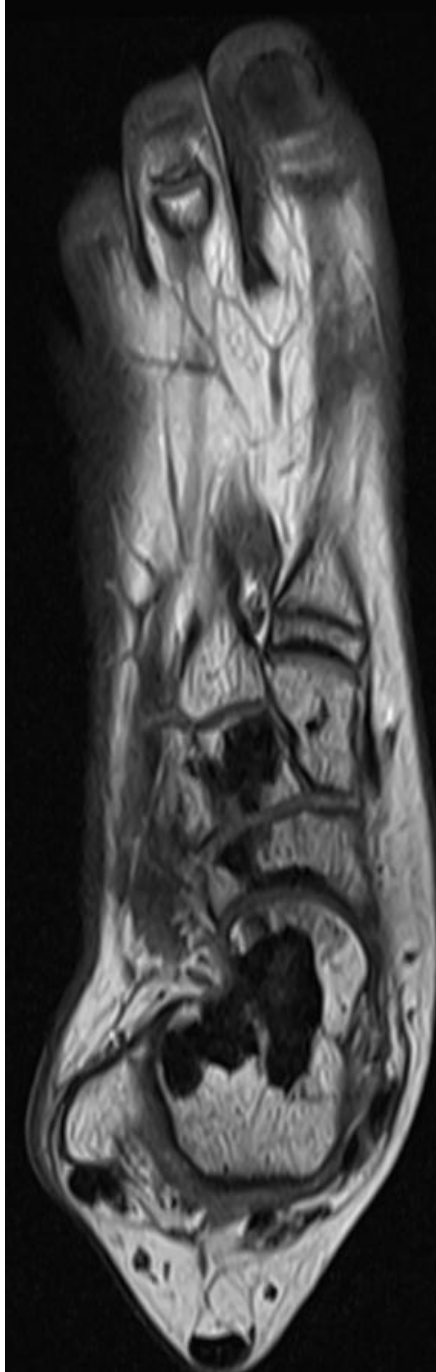

T1WI



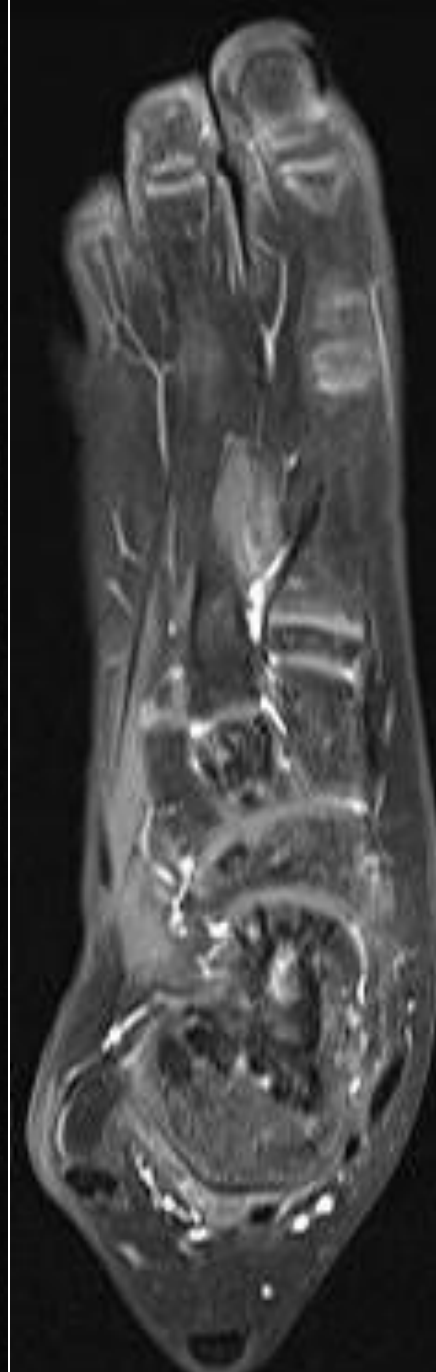

T1 GD FS



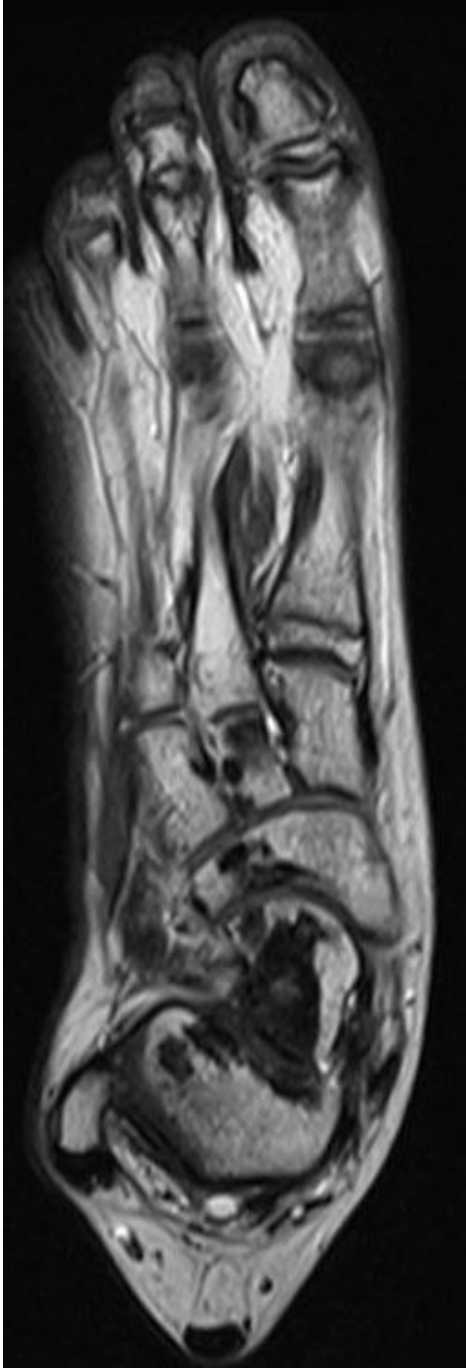

T2 in phase



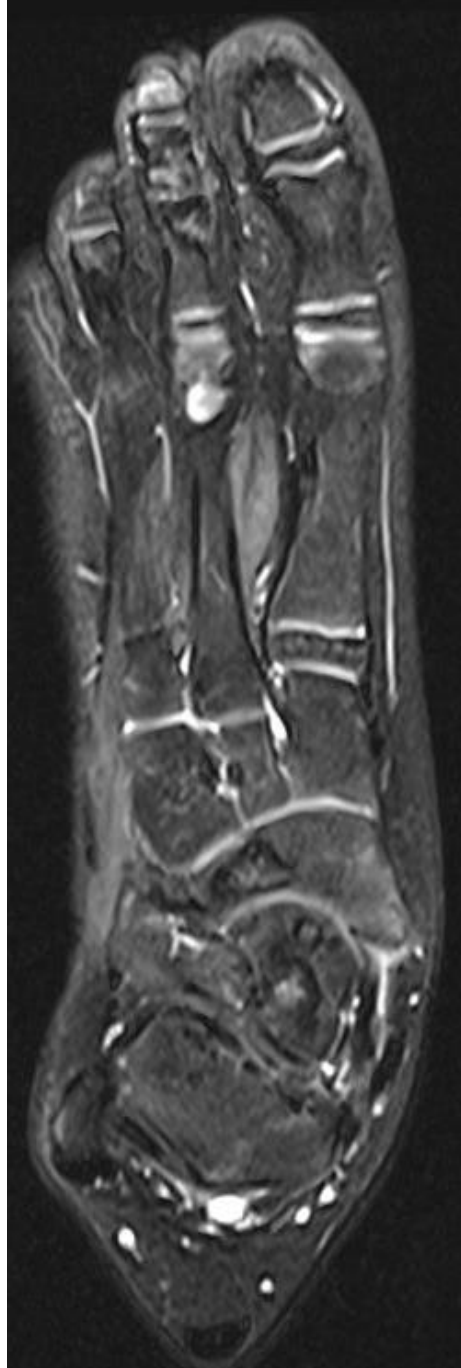

T2 water



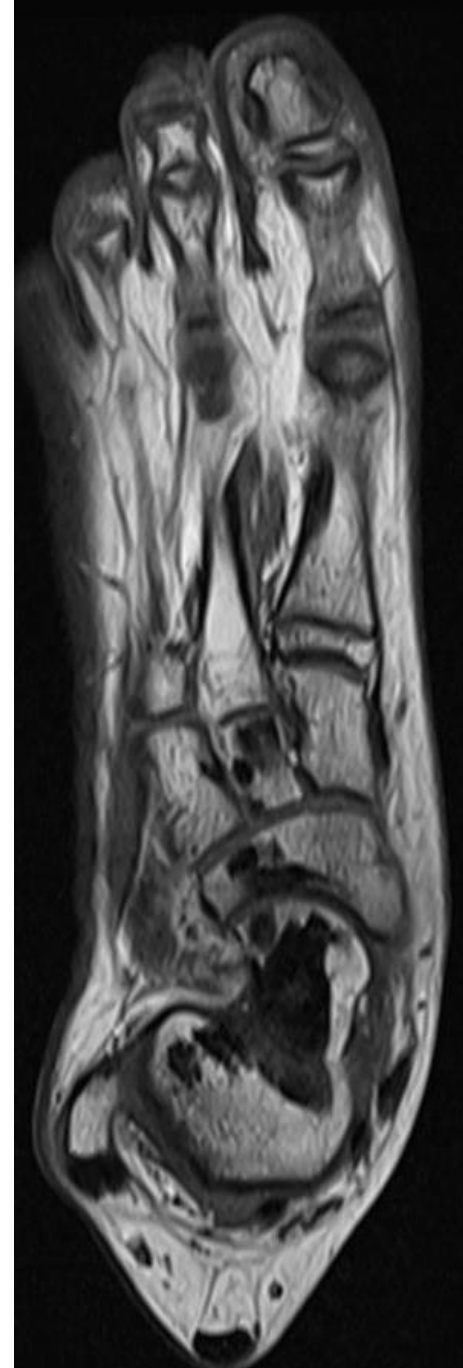

T1WI



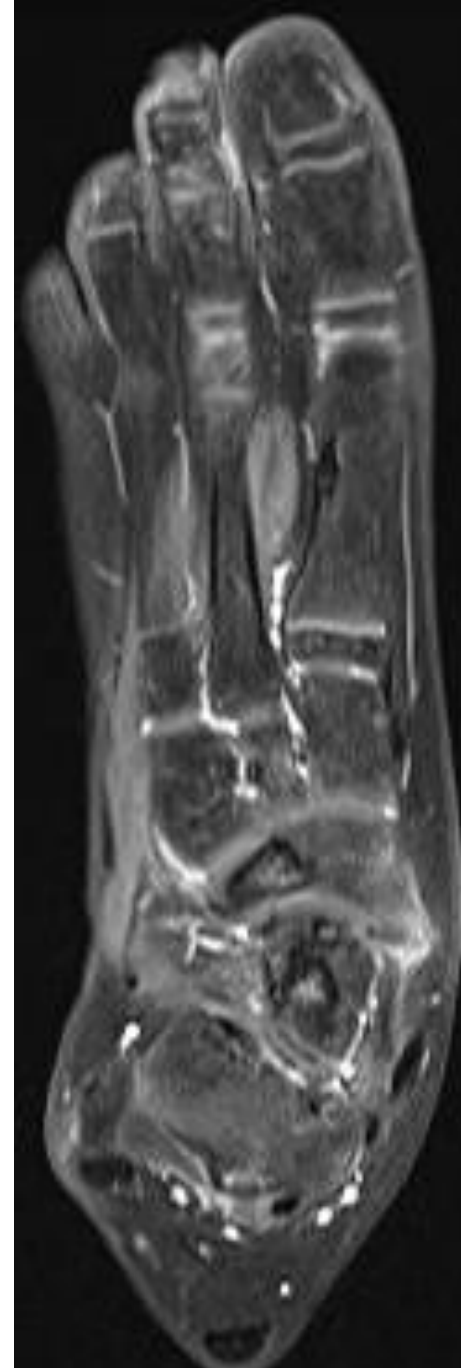

T1 GD FS

