

**SCOTTISH RITE**



# 15 yo Football Injury

Hamza Alizai, MD

Departments of Radiology



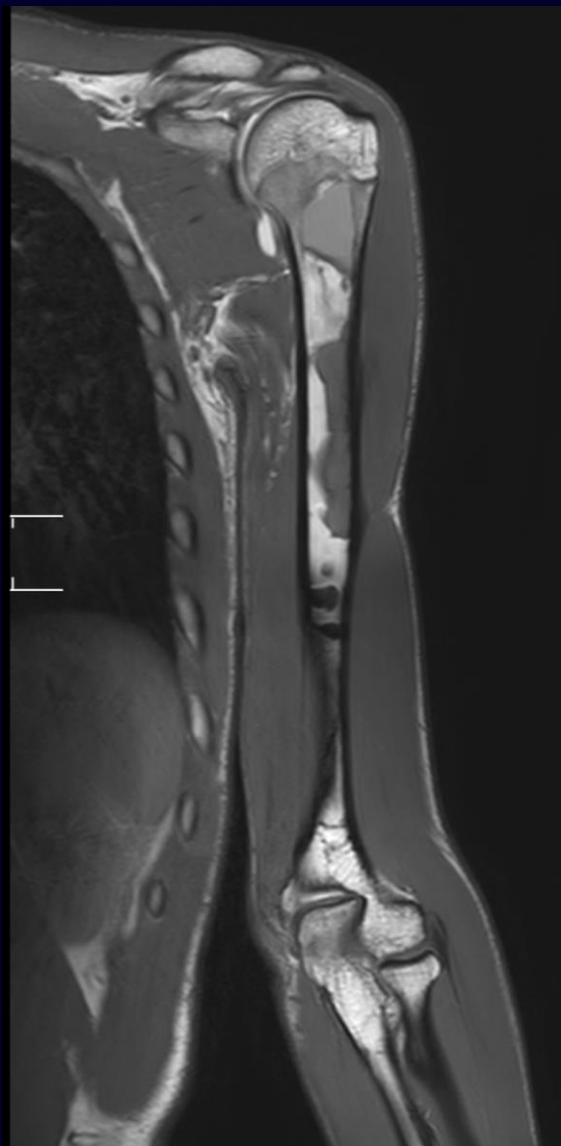

T1



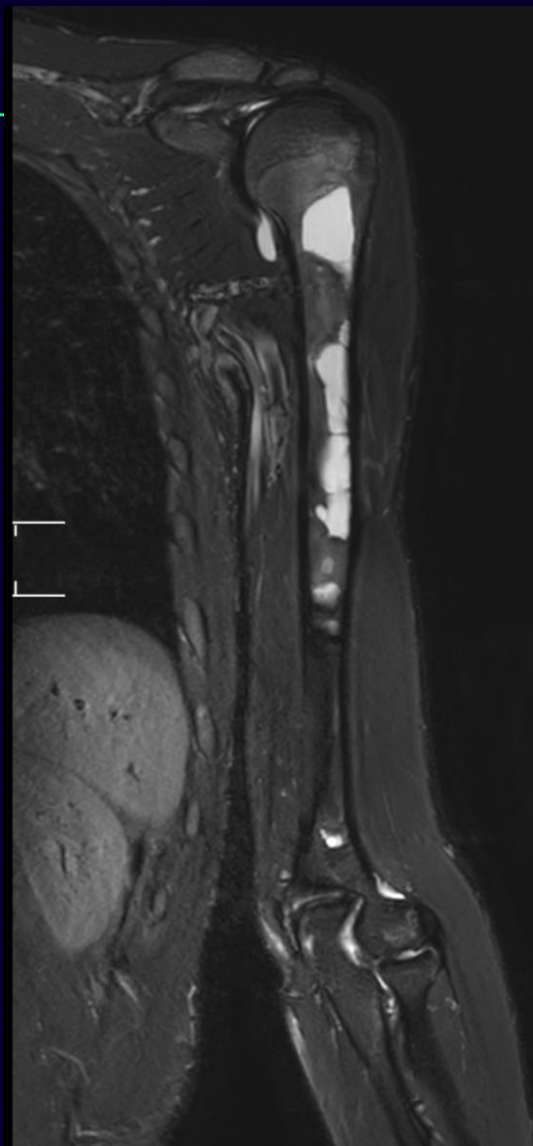

STIR



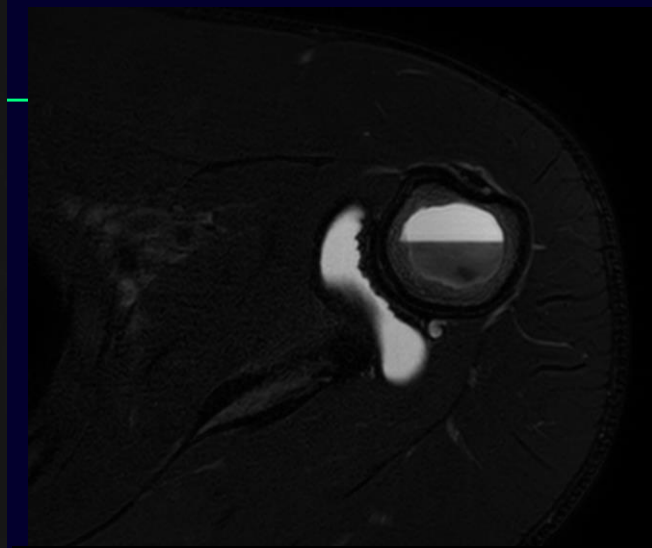

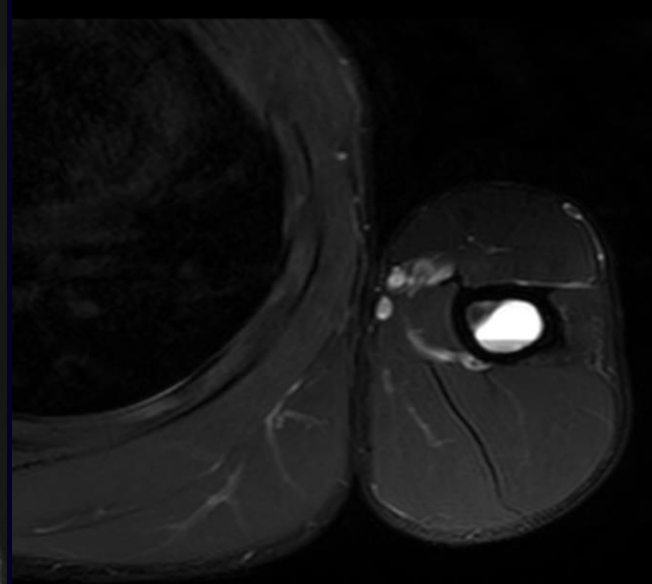

STIR

